

Dr Rob Foster rfoster@uoguelph.ca VetReproPath.com



## The Circle of Reproductive Life\*

Diseases of Sexual Development

Perinatal mortality

Stillbirth<sup>\$</sup>

Birth

Genital pathology

Oestrus Cycle — Conception

`From the day we arrive on the planet
And blinking, step into the sun
There's more to be seen than
can ever be seen
More to do than can ever be
done'\*

Embryonic mortality<sup>\$</sup>

Attachment



\$ Components of Failure of Pregnancy

Fetal development

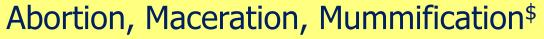





**Ovary** 

Uterine tube

Uterus

Cervix

Vagina

Vulva

Degeneration - cell death

Disturbances of growth

Circulatory disturbances

Minerals and pigments

Inflammation



#### Equid: Normal fetal gonadal hypertrophy

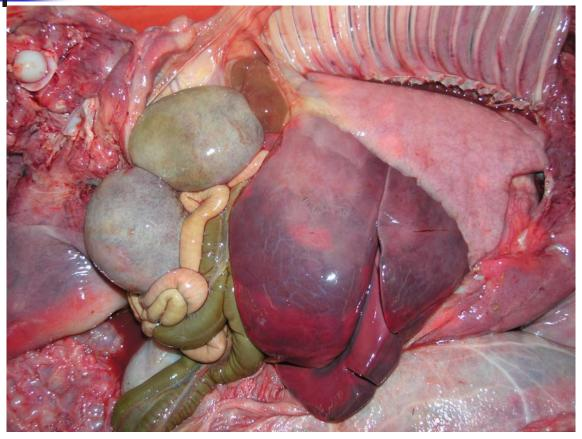

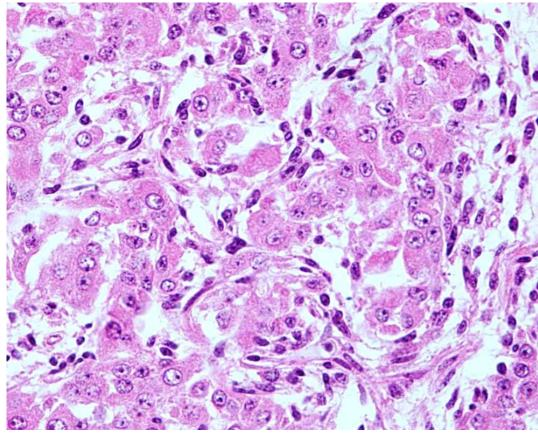







## Canid: ovarian atrophy (senescence)

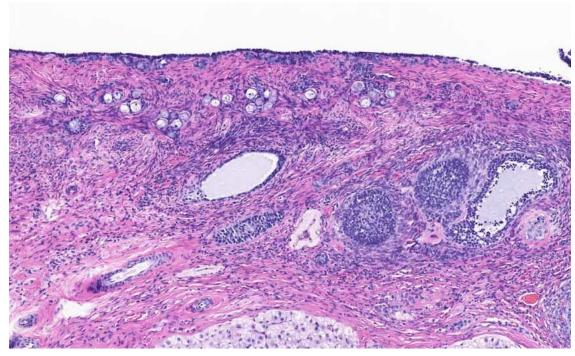

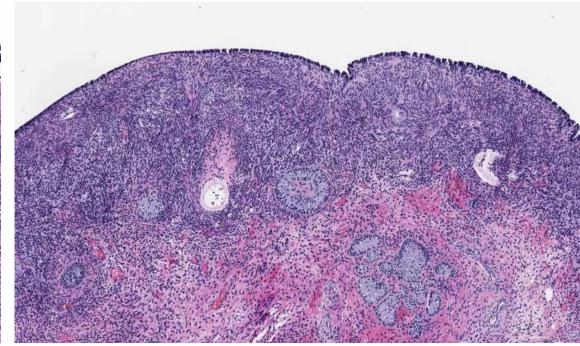



## Felid: ovarian interstitial cell hyperplasia

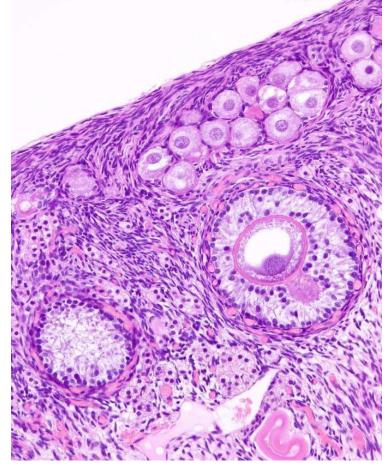

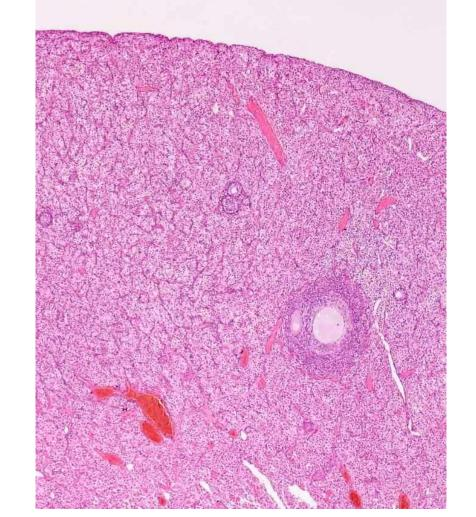



Normal ovary



## Ovaries of the (night)mare

- Normal follicles
- Anovulatory (transition) follicles
- Hydatid of Morgagni
- Inclusion cysts
- Haemorrhagic anovulatory follicles
- Single large cyst
- Cystic Sex Cord Stromal Tumour (granulosa cell tumour)



## Equid: Normal follicles early gestation

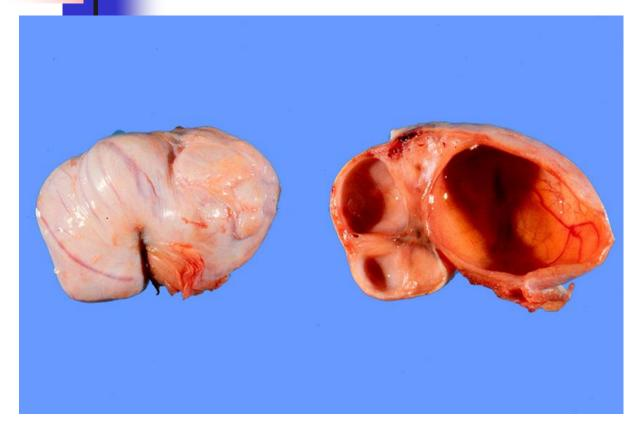

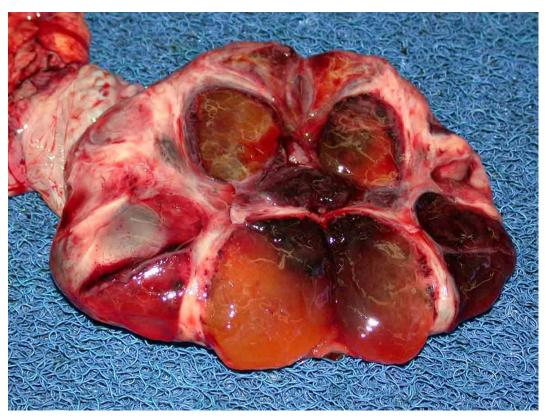

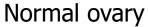





#### Equid: Anovulatory follicles

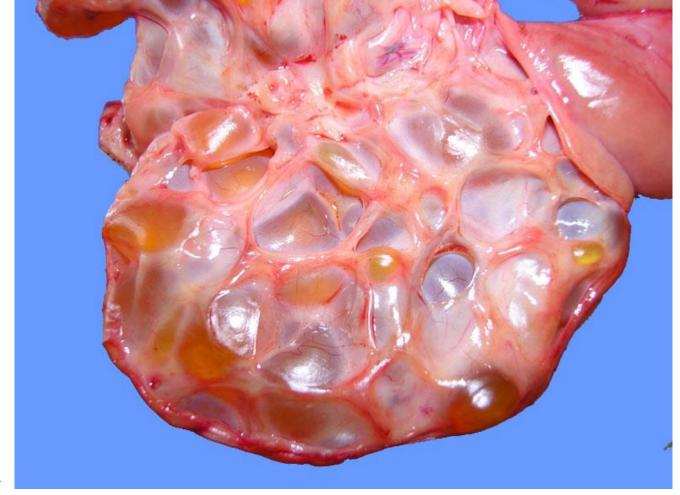



#### Equid: Haemorrhagic anovulatory follicles

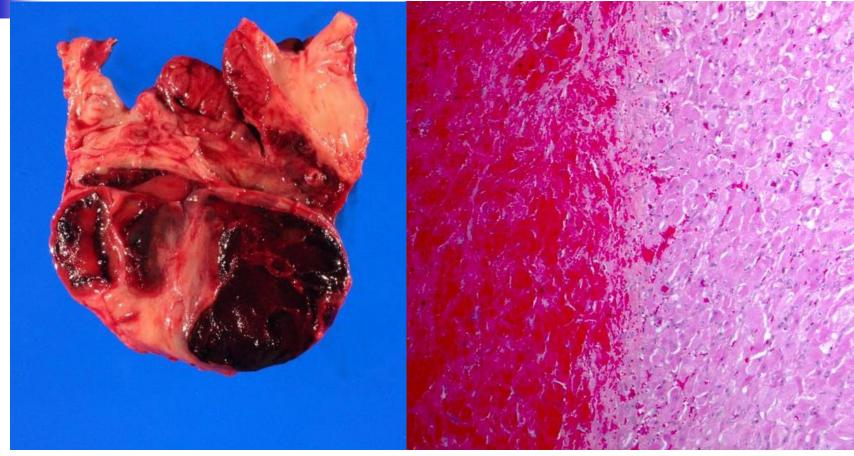



ONTARIO

DEPARTMENT OF PATHOBIOLOGY

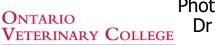

Degeneration – cell death Disturbance of Growth Circulatory Minerals and pigments Inflammation



## Equid: Epithelial inclusion cysts

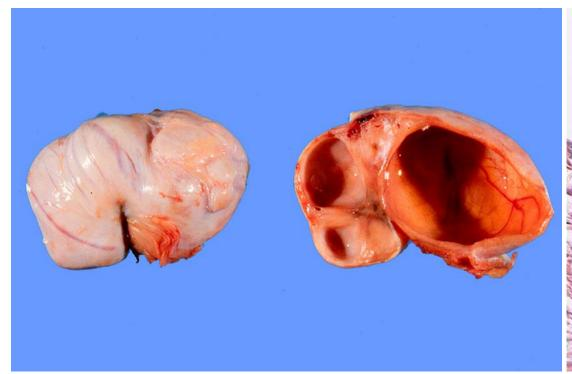

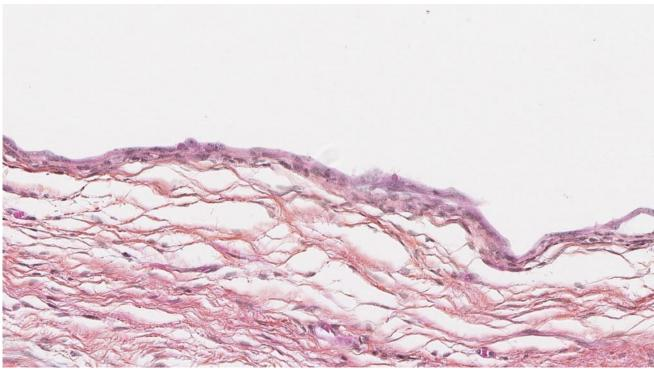





# Follicular cyst

- Follicle is larger than normal for the species
- Fails to ovulate
- Unresponsive to luteinizing hormone
- Hormonal dysregulation
- Corticosteroids, stress,
- Produces estrogen persistent estrus
- Initiate anestrus in sows.



#### Bovid: Follicular cysts (cystic ovarian disease)

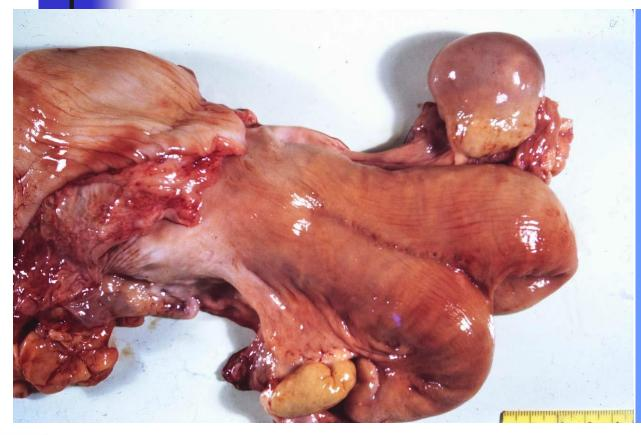

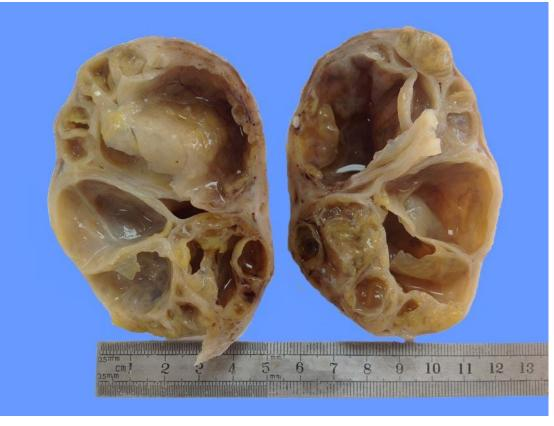



#### Suid: Cystic Ovarian Disease

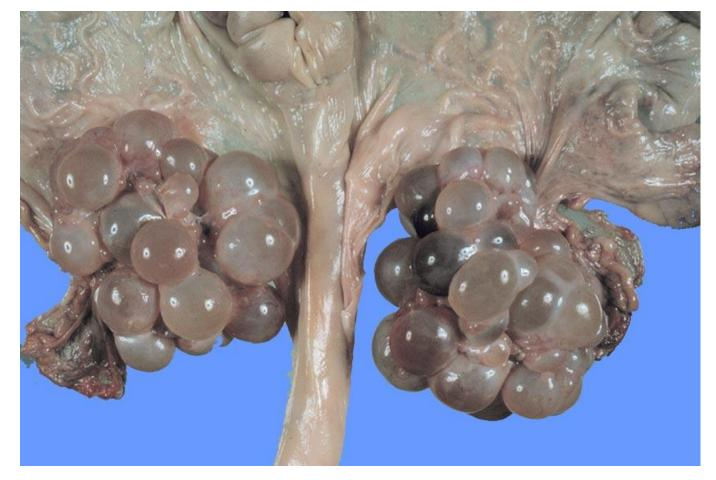



#### Canid: follicular cyst

- All follicles are 'cystic'
- Must be larger than normal reference range

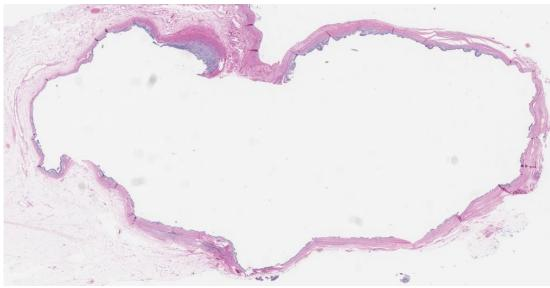

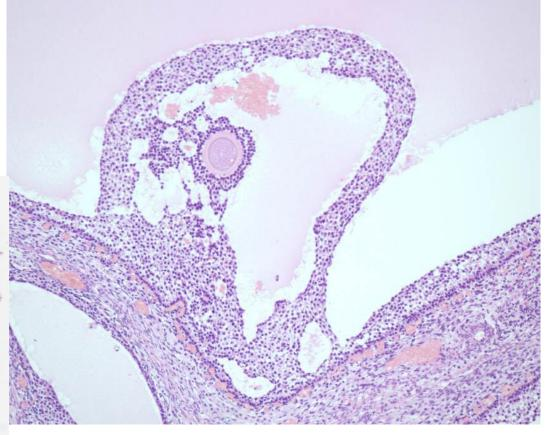







#### Bovid: Luteinised cyst

 Follicular cyst with some luteinisation

 Cystic corpus luteum is a normal CL with a cystic center (common in dogs)

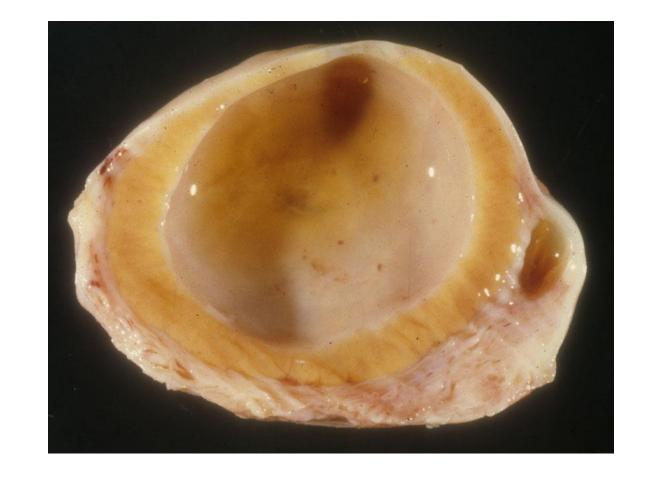



# Canid: cystic bursa

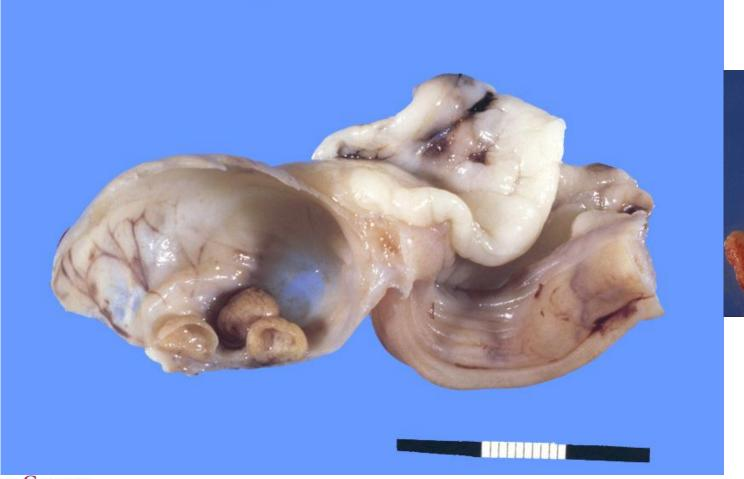

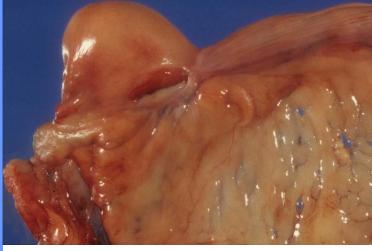



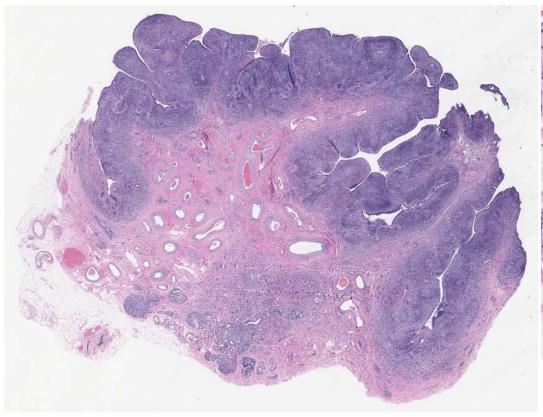

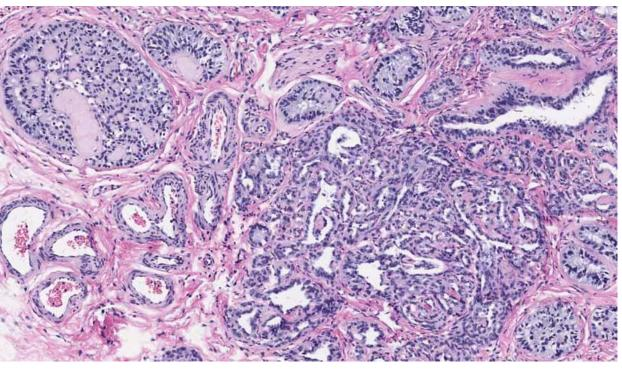







# Canid: Ovary – cystic rete ovarii

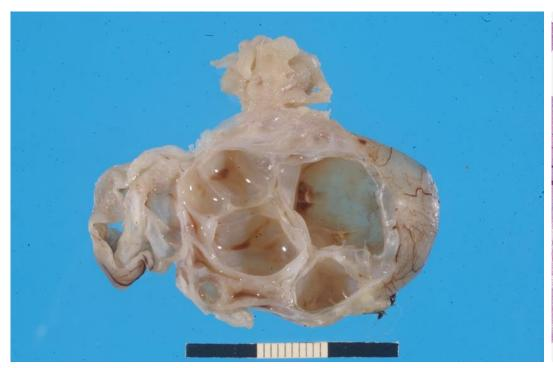

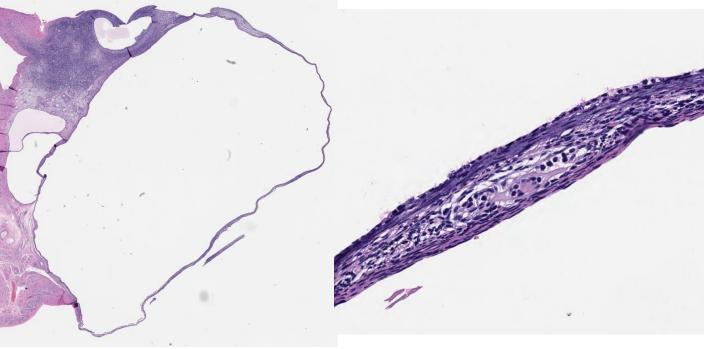





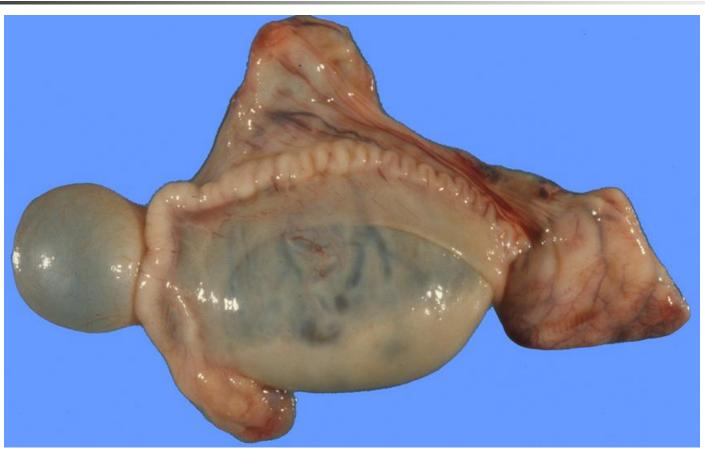

Hydatid of Morgagni





#### Ovarian neoplasms

- Epithelial
- Sex cord stromal tumor
  - Granulosa cell tumour
  - Theca cell tumour
  - Luteoma
- Germ cell tumors
  - Dysgerminoma
  - Teratoma
- Other



## Canid: cystadenoma

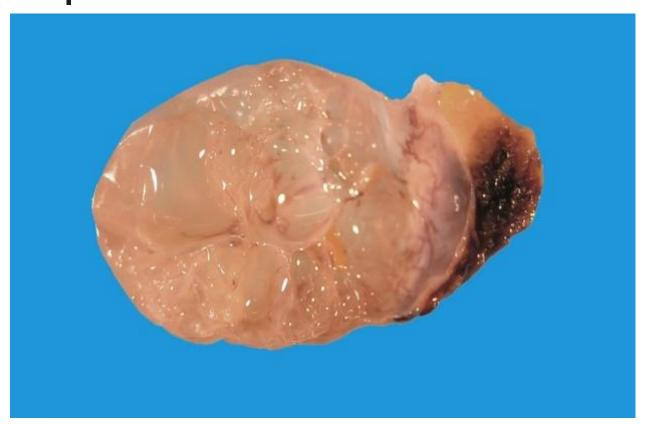

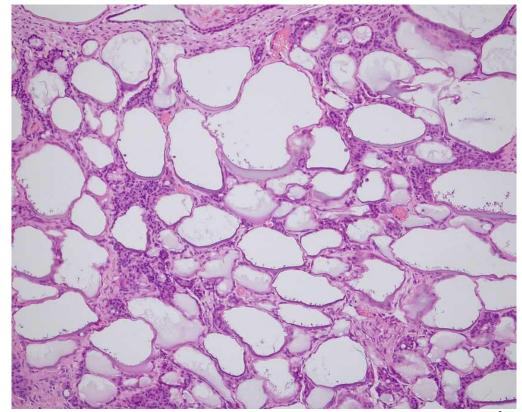





#### Epithelial tumor: Ovarian adenoma

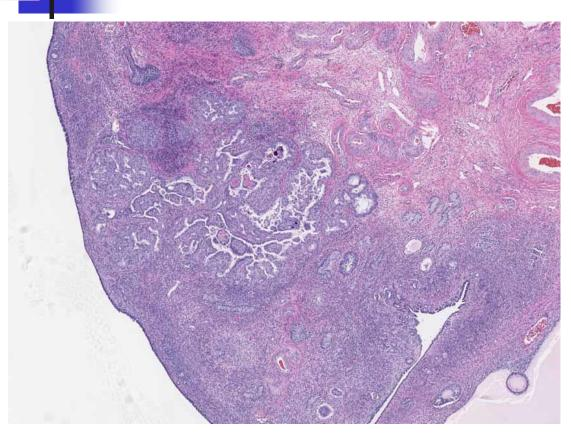

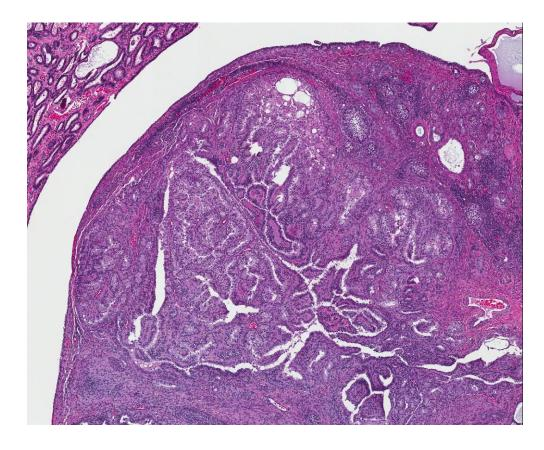



#### Epithelial tumor - adenocarcinoma

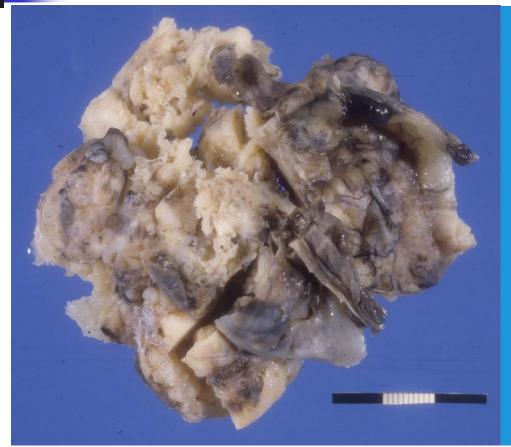

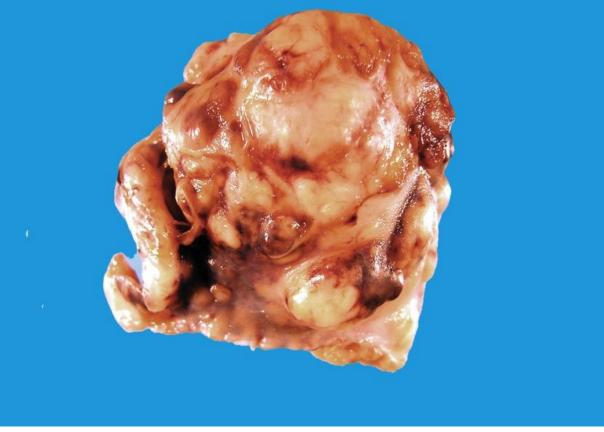





#### Canid: adenocarcinoma, bilateral

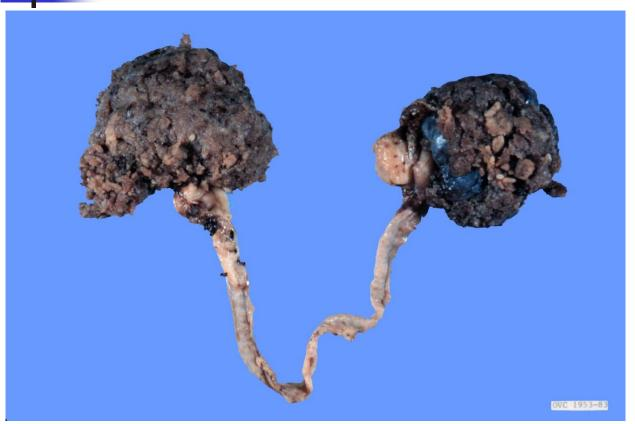

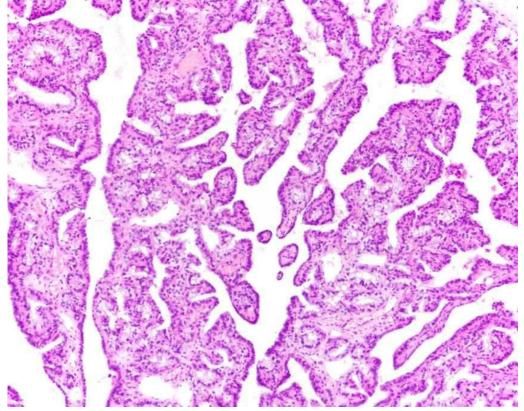







#### Epithelial tumour; adenocarcinoma

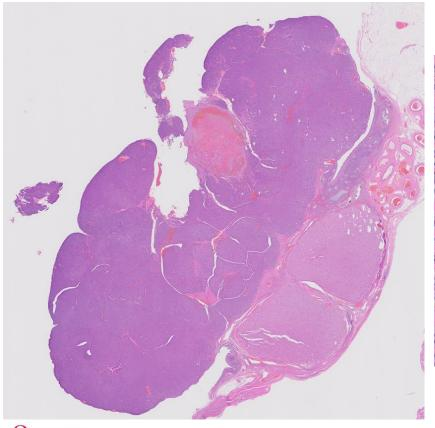

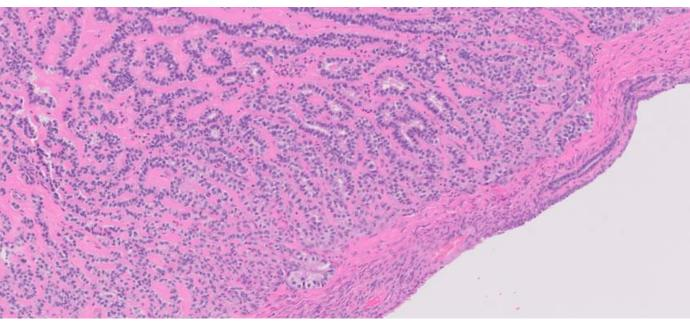







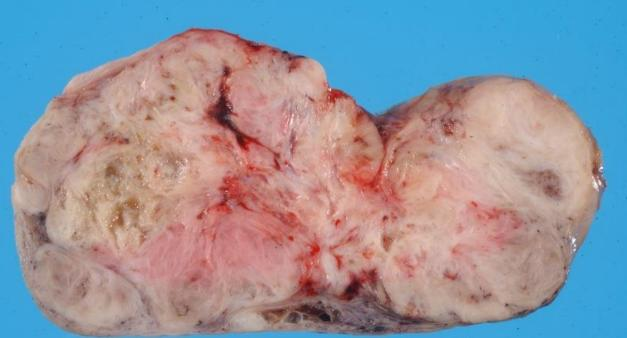

# Granulosa cell tumor

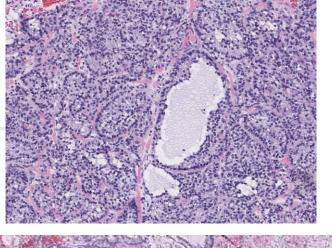

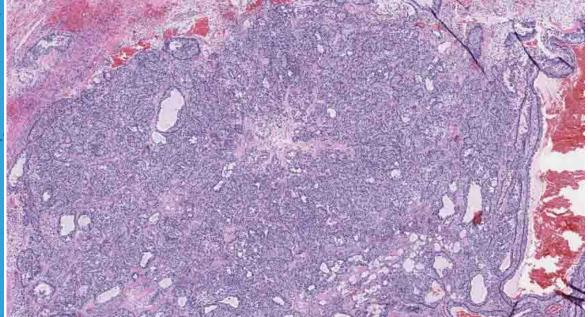





#### Sex cord Stromal Tumour

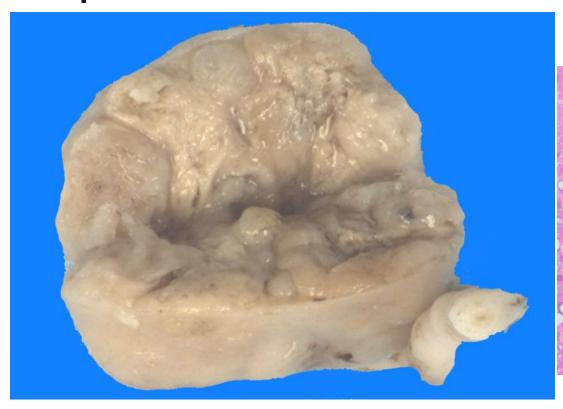

#### Luteoma

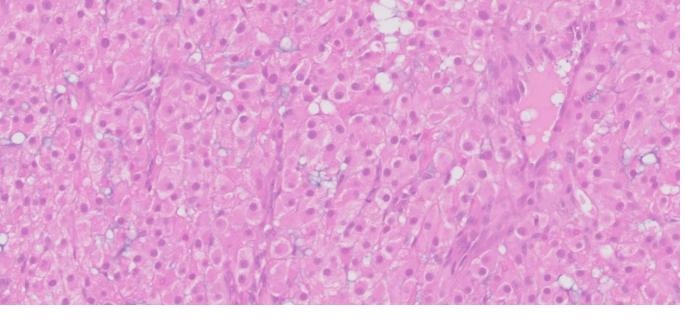

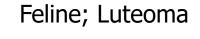



#### Sex cord Stromal Tumour

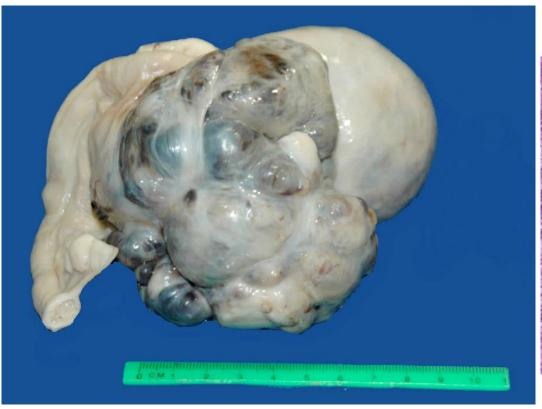

#### Thecoma

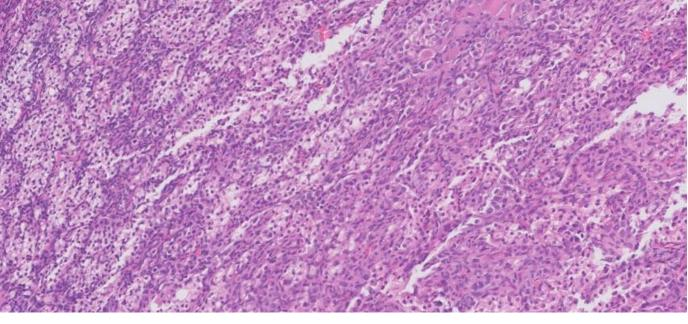

## Germ cell tumour: dysgerminoma

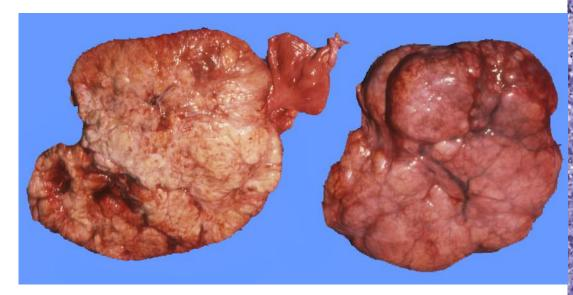

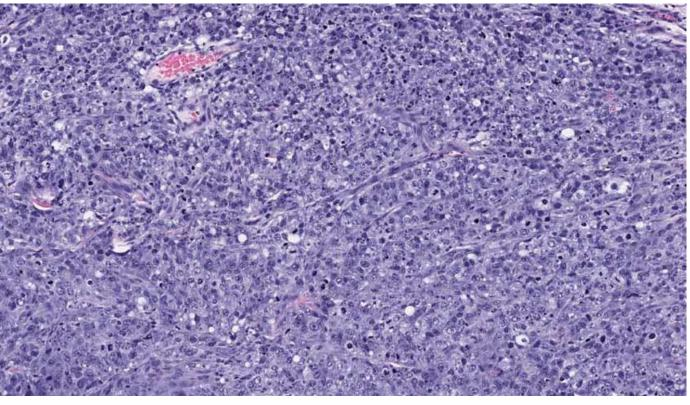





#### Germ cell tumour: teratoma

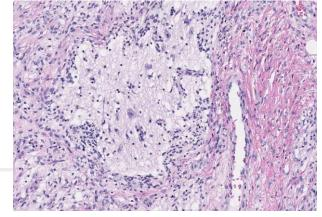

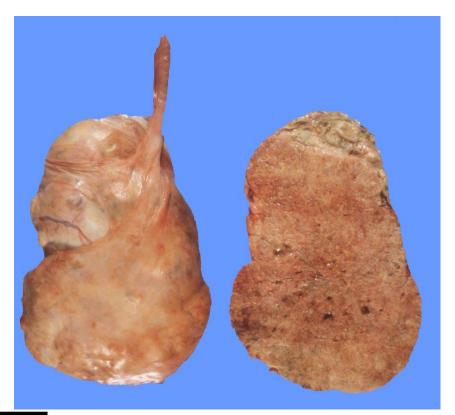

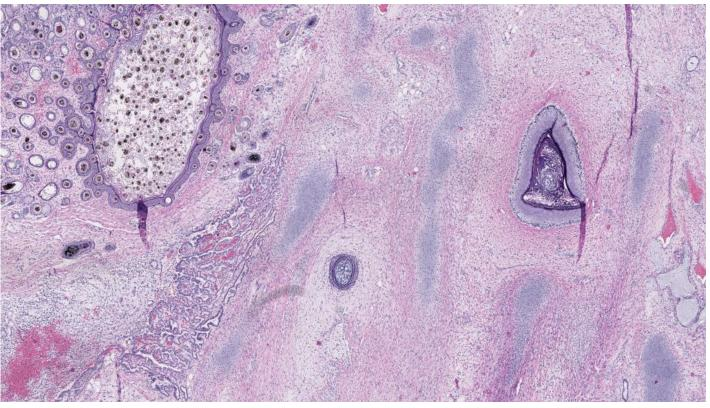





#### Equid: Ovarian haemorrhage

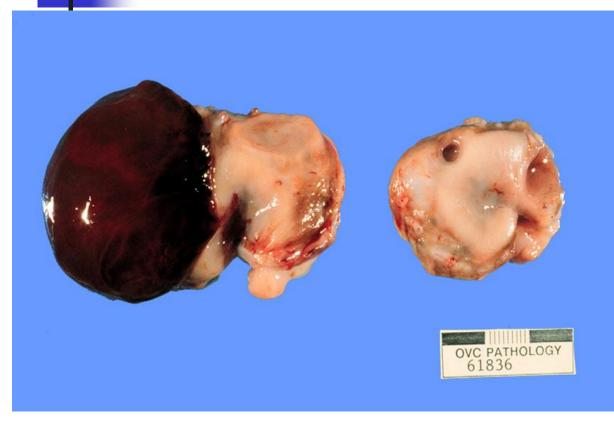

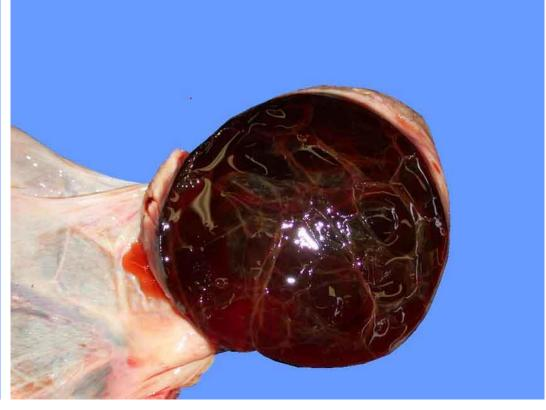



## Perioophoritis (periovaritis): Feline

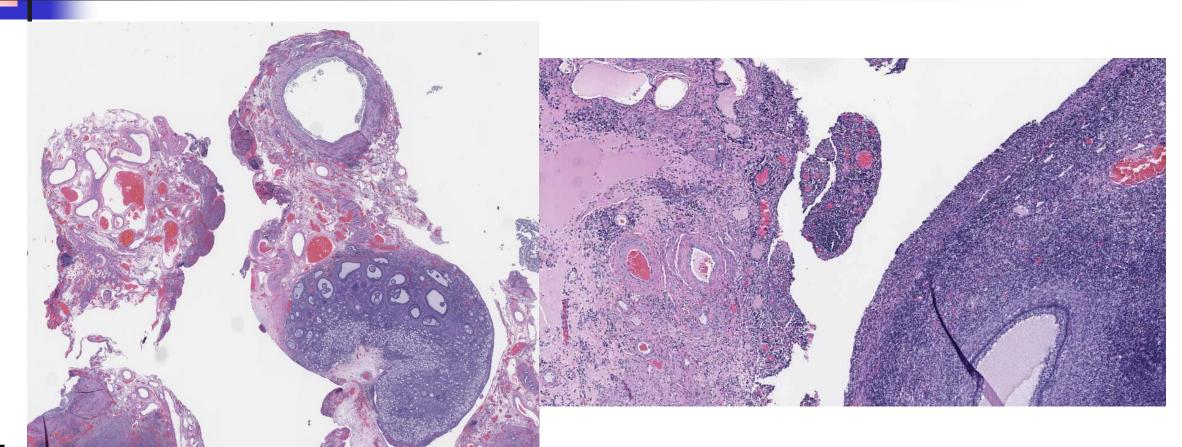







Ovary **Uterine tube** 

**Uterus** 

Cervix

Vagina

Vulva

Degeneration - cell death
Disturbances of growth
Circulatory disturbances
Minerals and pigments
Inflammation



## Hydrosalpinx

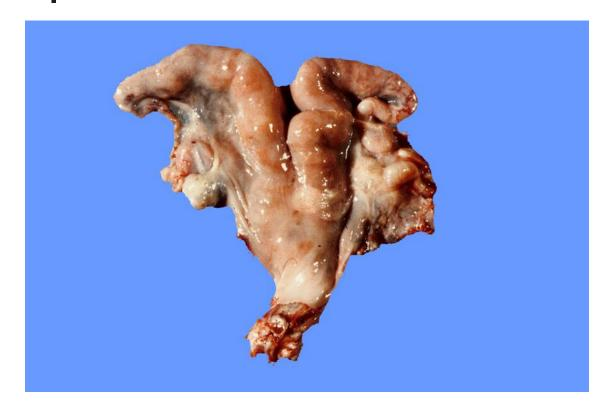

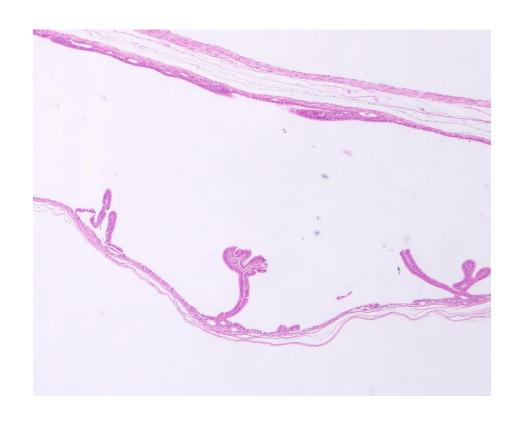



Ovine

Photograph compliments of Dr Philip Ladds

# Pyosalpinx

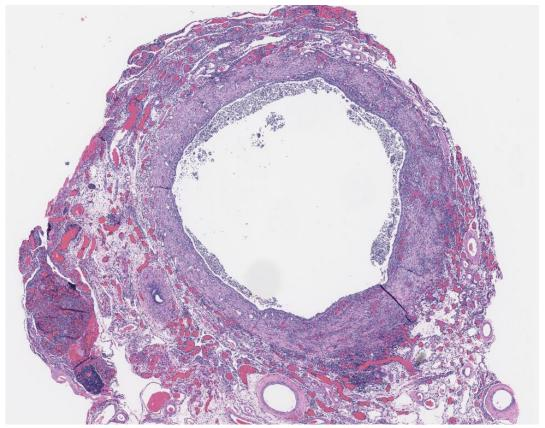

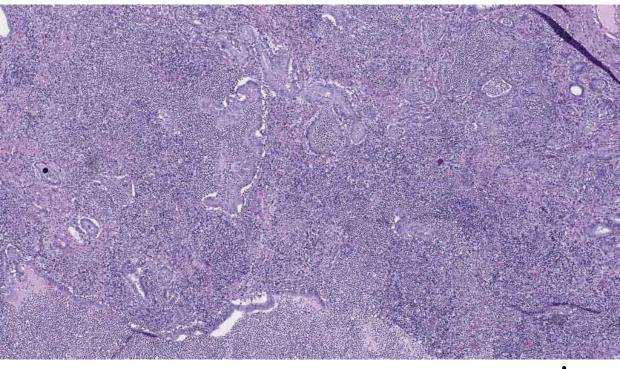









# Female Genital Pathology

Ovary
Uterine tube

#### **Uterus**

Cervix Vagina Vulva Degeneration - cell death
Disturbances of growth
Circulatory disturbances
Minerals and pigments
Inflammation





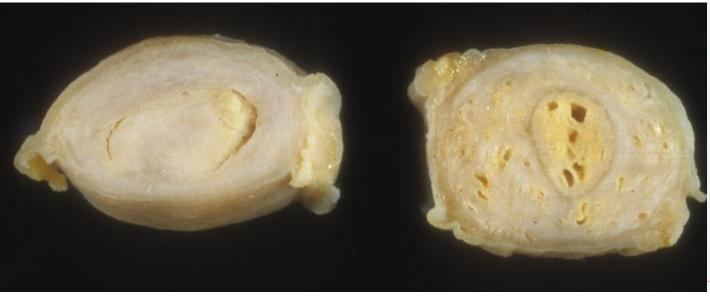

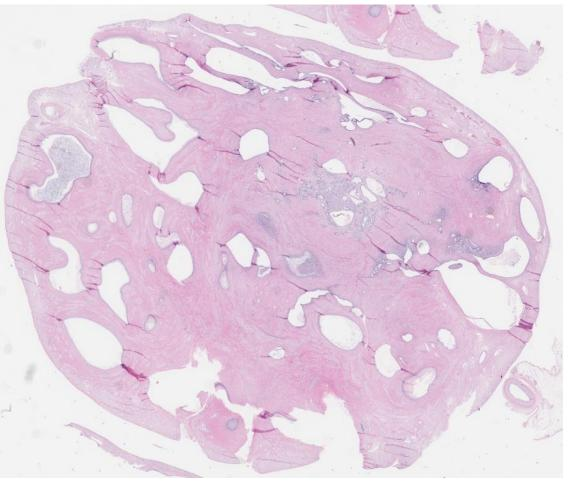



# **Uterus: Adenomyosis**

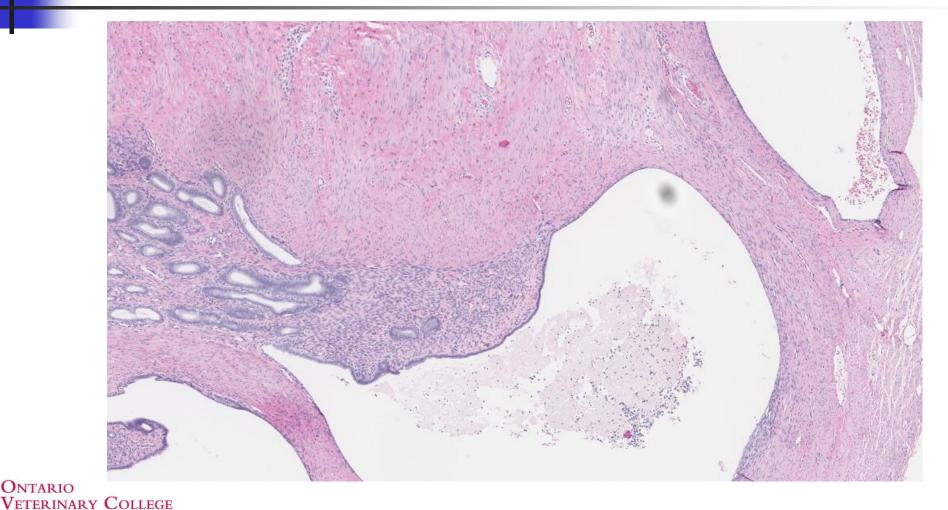





# Serosal inclusion cysts - canine

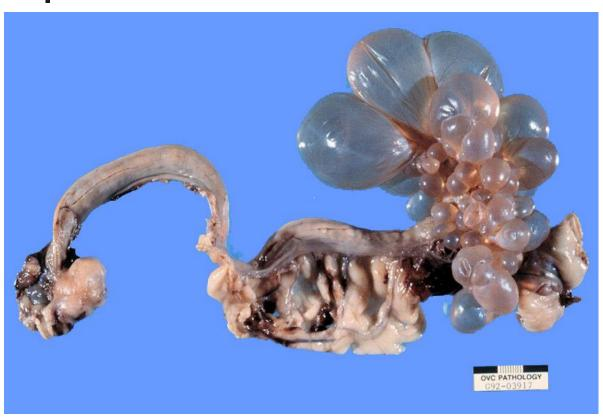

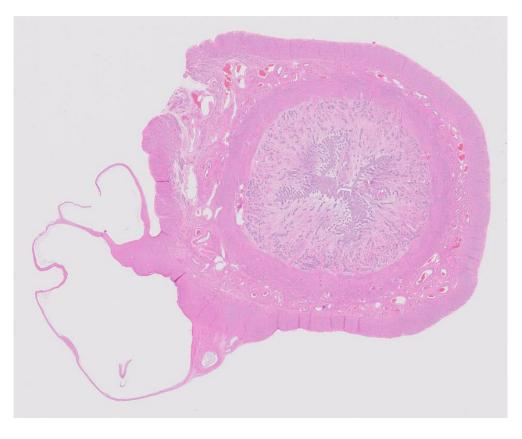



# Serosal inclusion cyst - dog

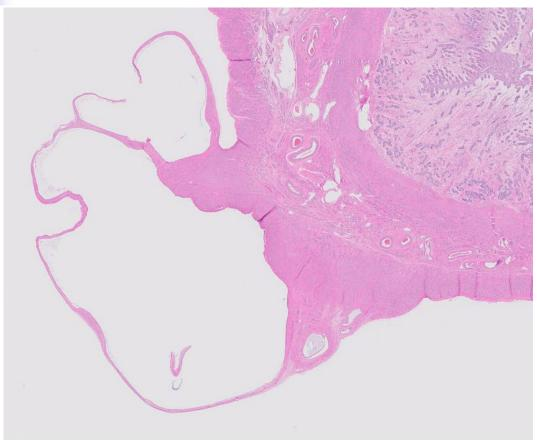

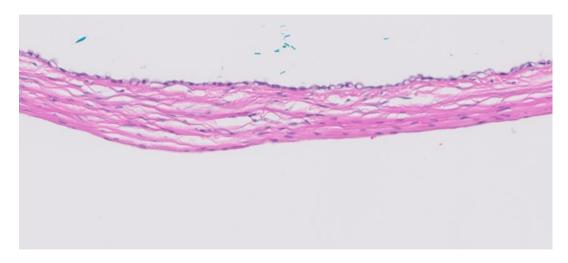



# Hydrometra; feline

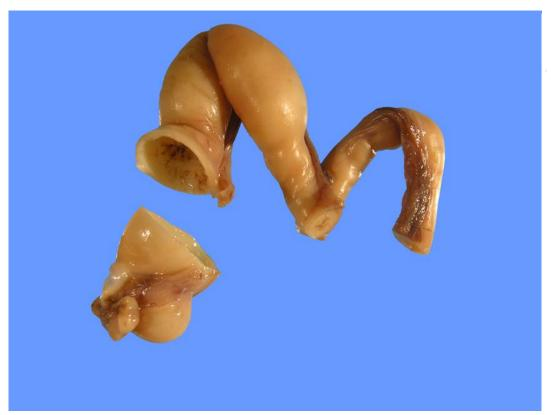

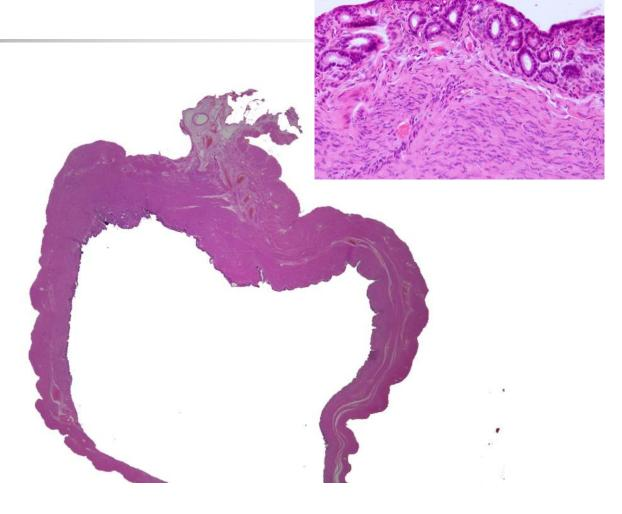



# Hydrometra

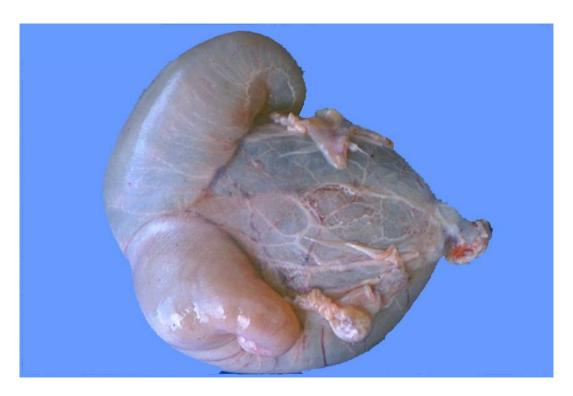

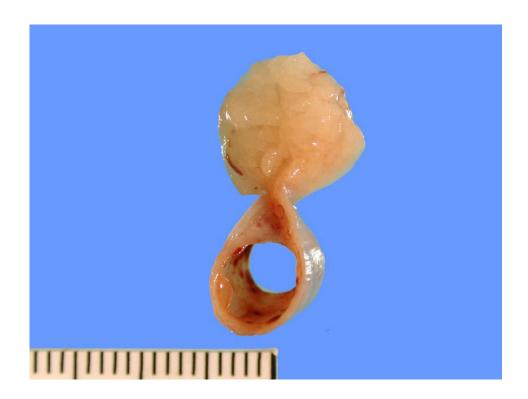



Canine



# Felid: Endometrial hyperplasia

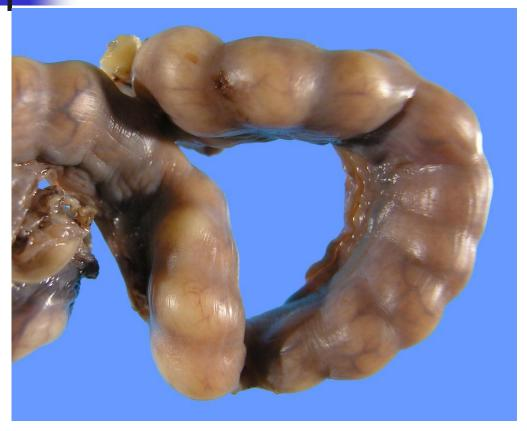

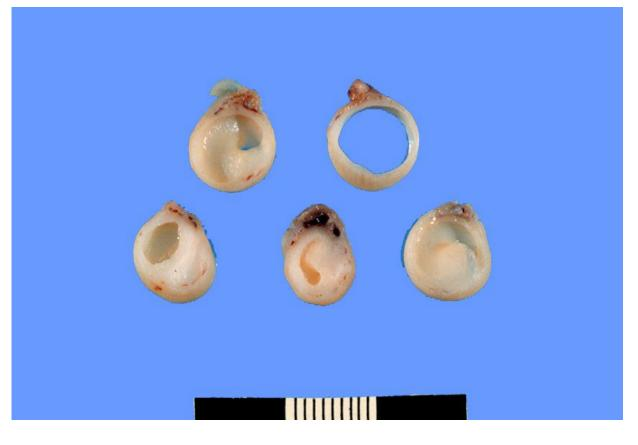





# Felid: Endometrial hyperplasia

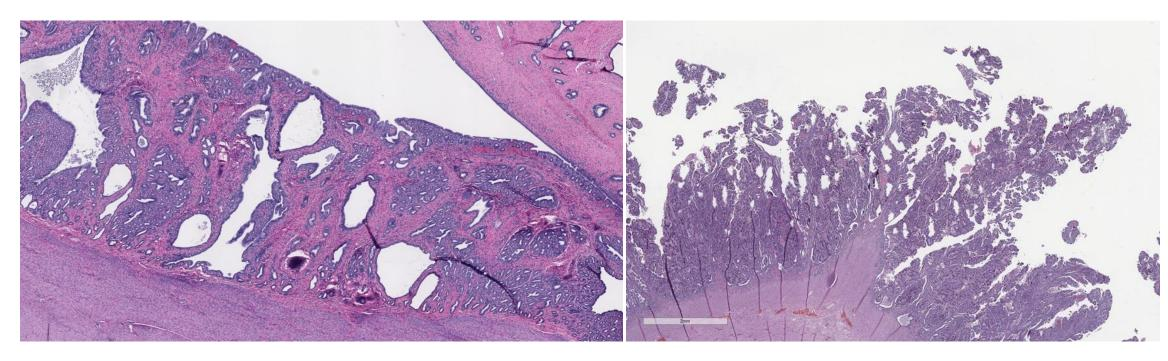

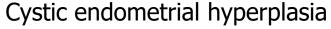

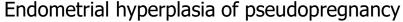



# Canid: Cystic endometrial hyperplasia

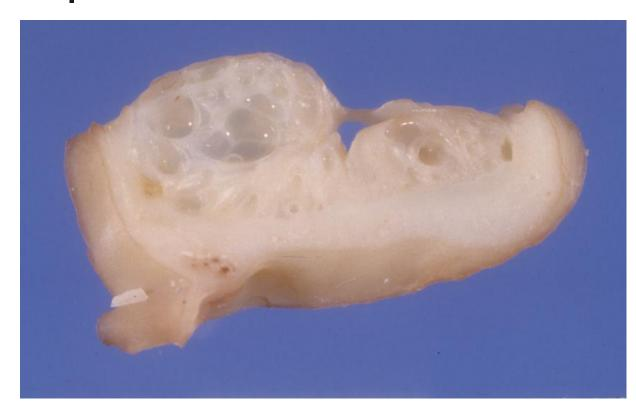

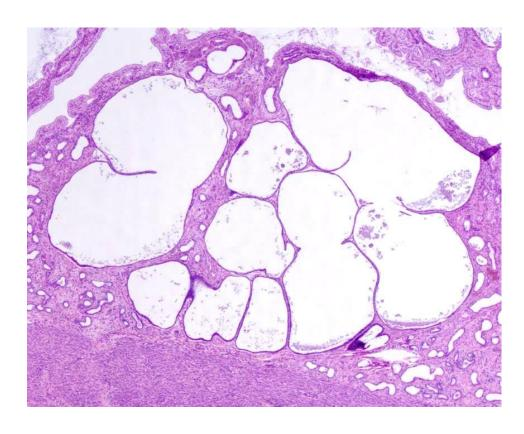





#### Canid: Cystic endometrial hyperplasia (CEH)

Chicken or egg

- Dogma
  - long diestral period
  - hormonal cycles without pregnancy
  - endometrial hyperplasia
  - bacterial infection
  - Pyometra (more later)

- "new" pathogenesis
  - Long diestral period
  - Bacterial infection
  - Hormonal cycles without pregnancy
  - endometrial hyperplasia
  - Pyometra (more later)





# Felid: Endometrial polyp

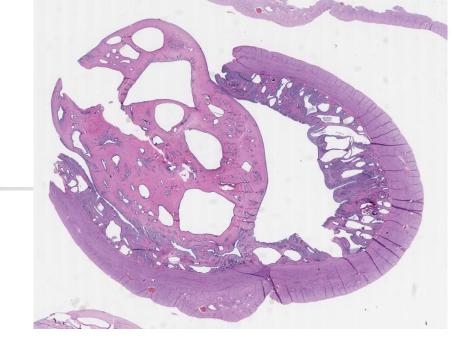

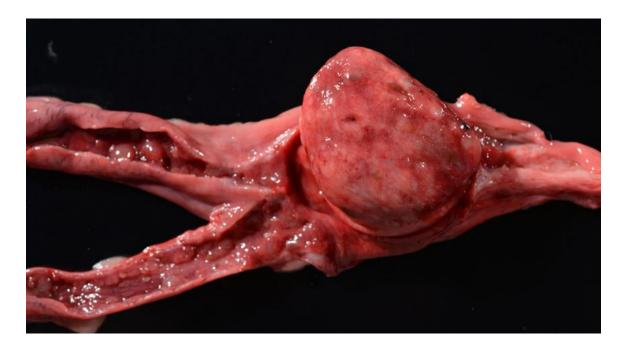





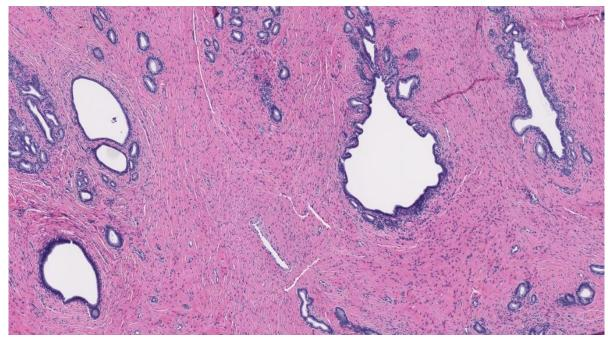

# Canid: post partum endometrium

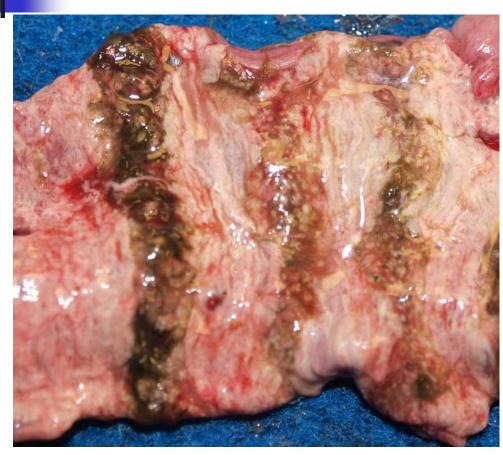

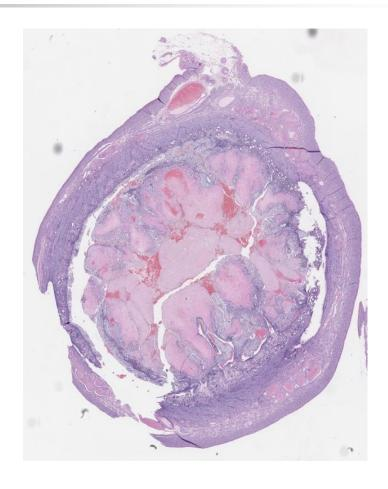







# Post partum endometrium

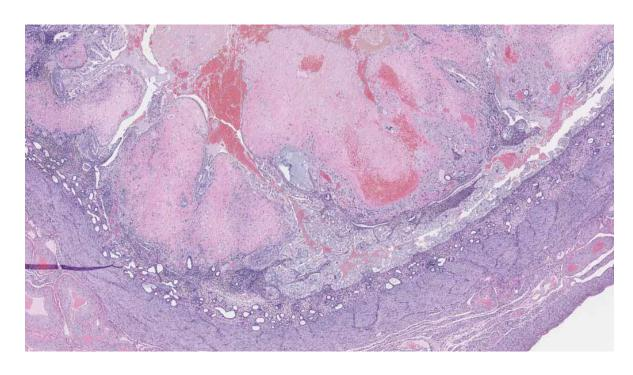

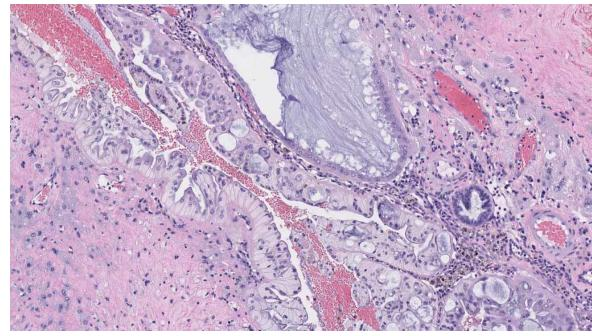



# Canid: Subinvolution of placental sites

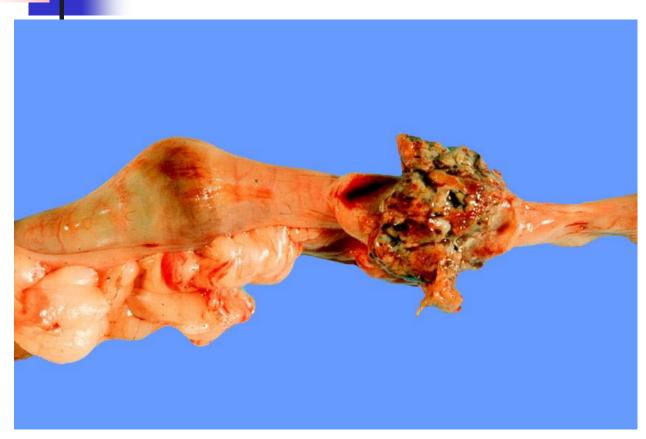

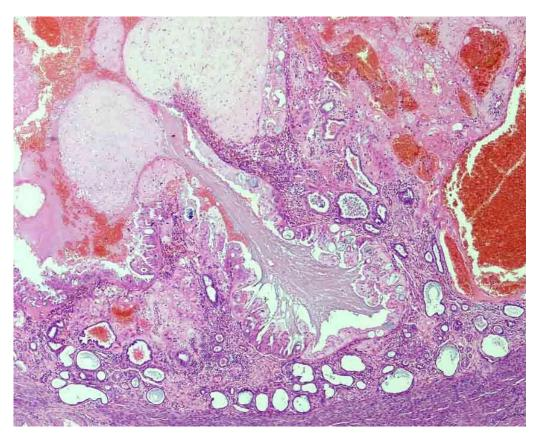



### Canid: Subinvolution of placental sites (SIPS)

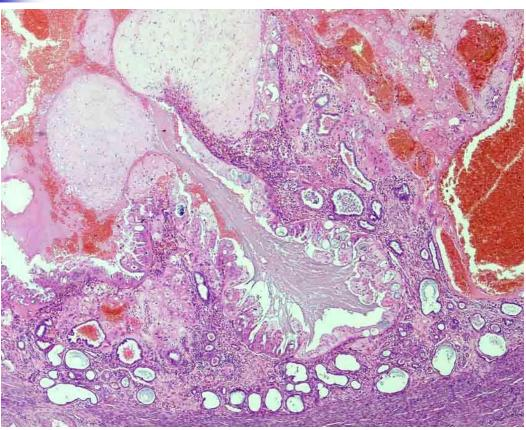

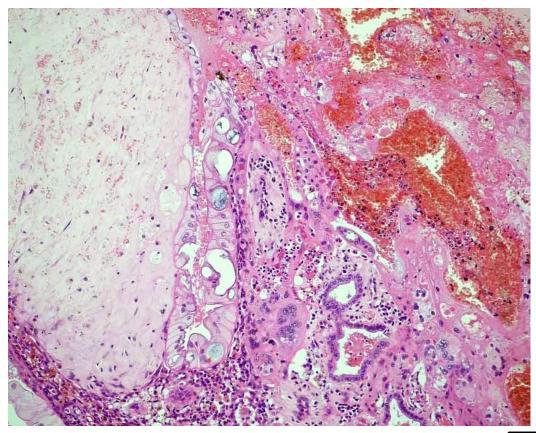







# Canid: Localised Hyperplasia of Pseudopregnancy / Pseudoplacentation endometrial hyperplasia

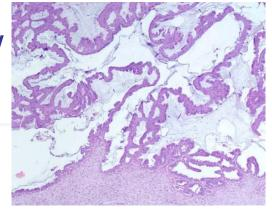

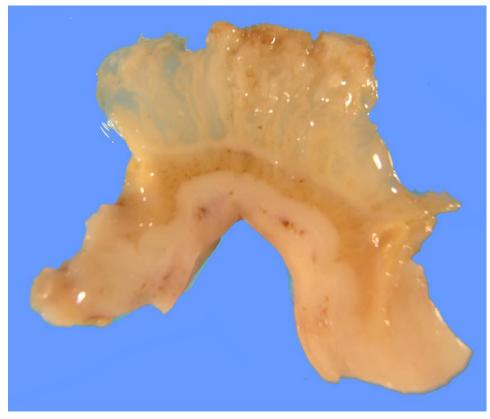

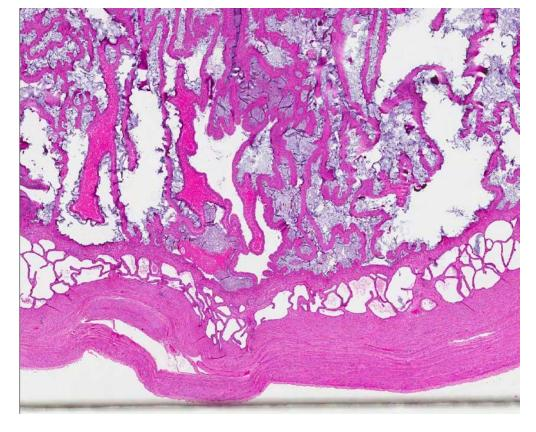





# Uterine neoplasia

- Epithelial
  - adenocarcinoma
- Mesenchymal
  - Smooth muscle tumor (leiomyoma)
- Round cell
  - lymphoma
- Other (mixed tumors)
  - adenomyoma





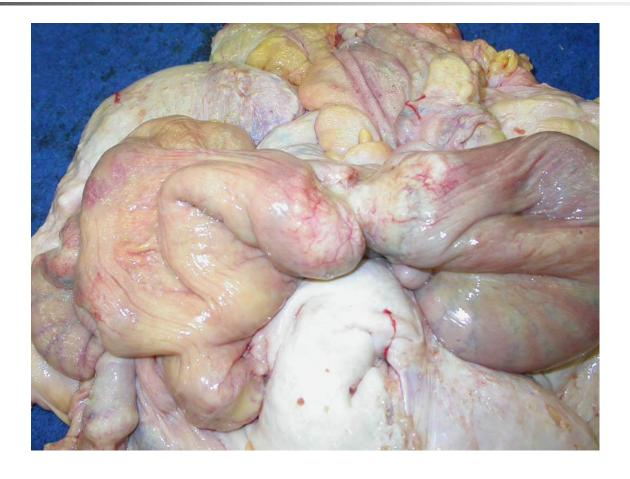





#### Canid: Endometrial adenocarcinoma

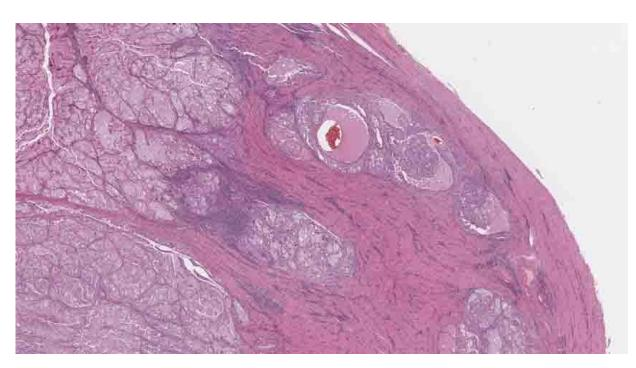

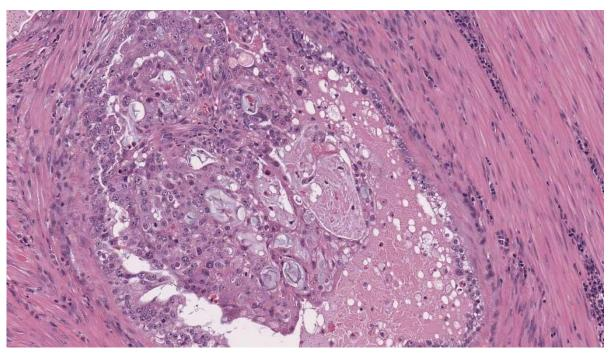

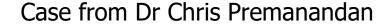





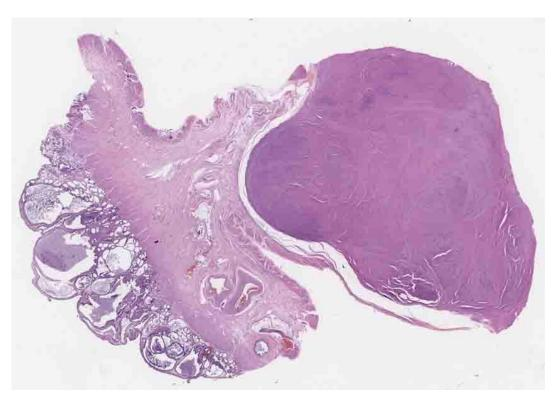

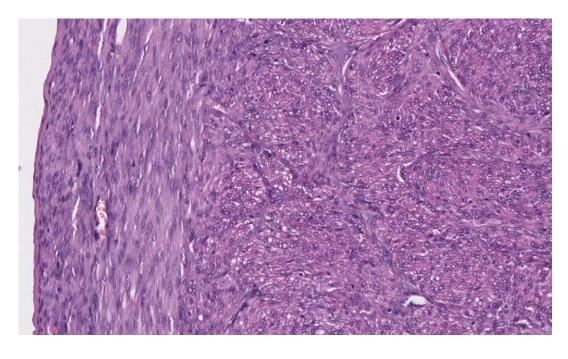





Degeneration – cell death

# Bovid: lymphoma

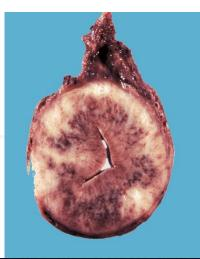

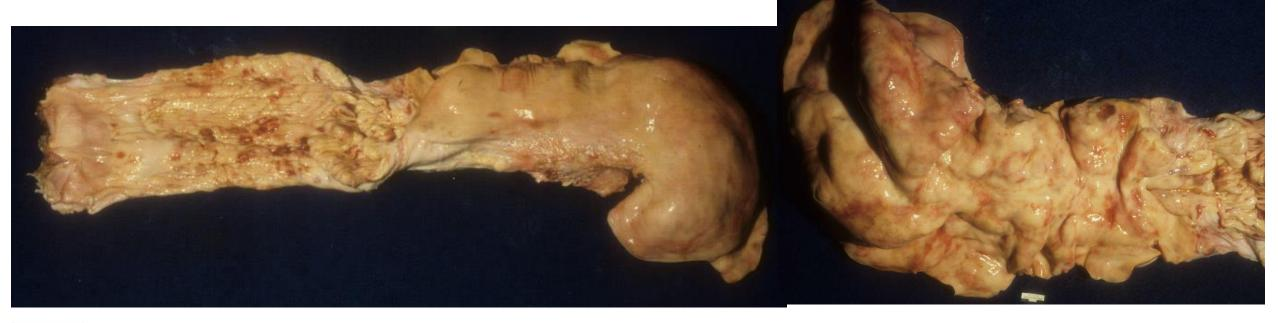



#### Felid: Uterine torsion

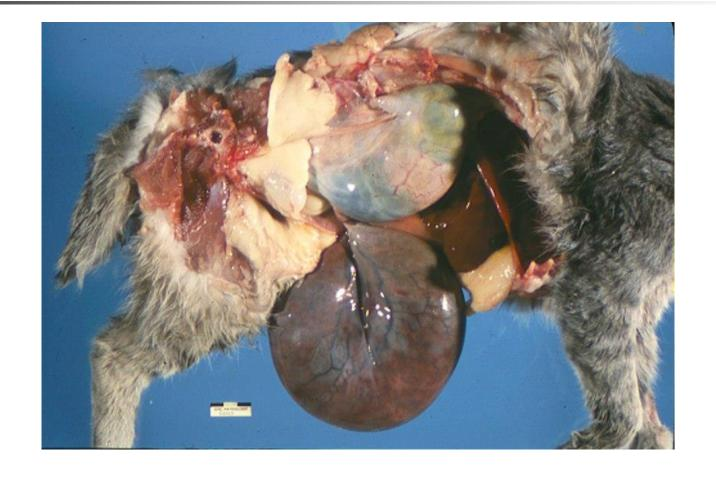



# Bovid: post partum endometrium

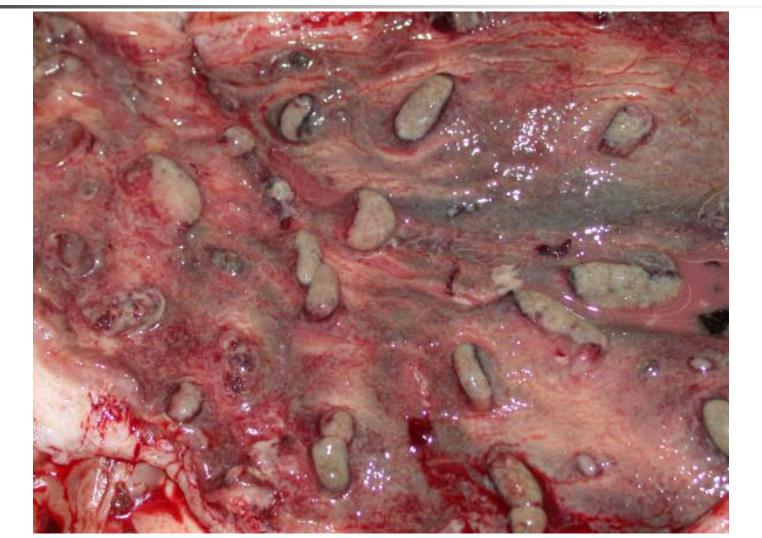



# Bovid: Postpartum metritis

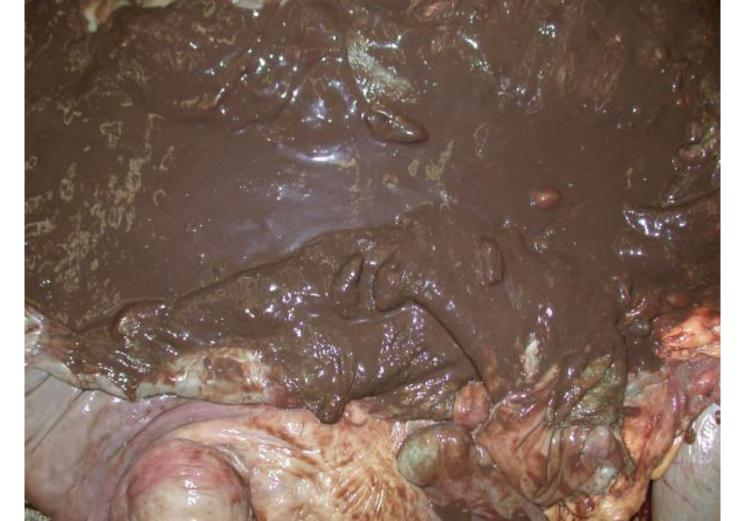



# Canid: CEH/Pyometra

'New' scheme

- Canine endometrium is primed for pregnancy
- Bacteria, foreign material, embryo induces hyperplastic changes
- CEH and Pyometra are epiphenomena



# Canid: Pyometra and CEH

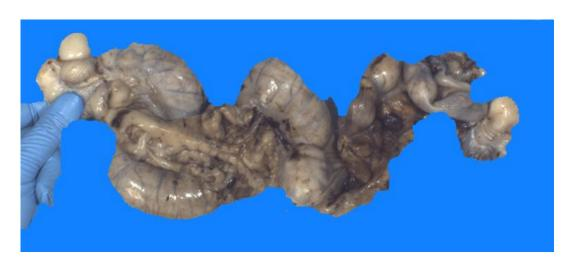

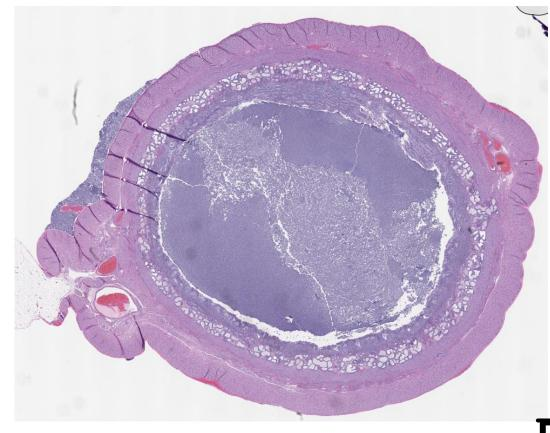



# Canid: Pyometra – many faces

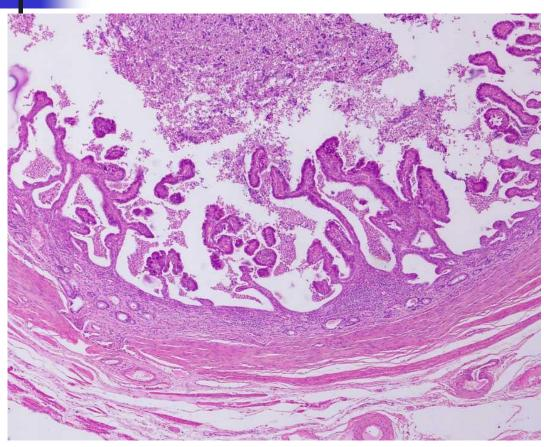

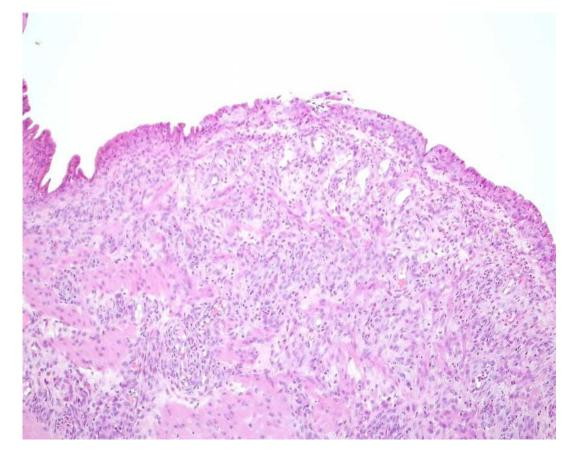





# Canid: Endometritis without pyometra

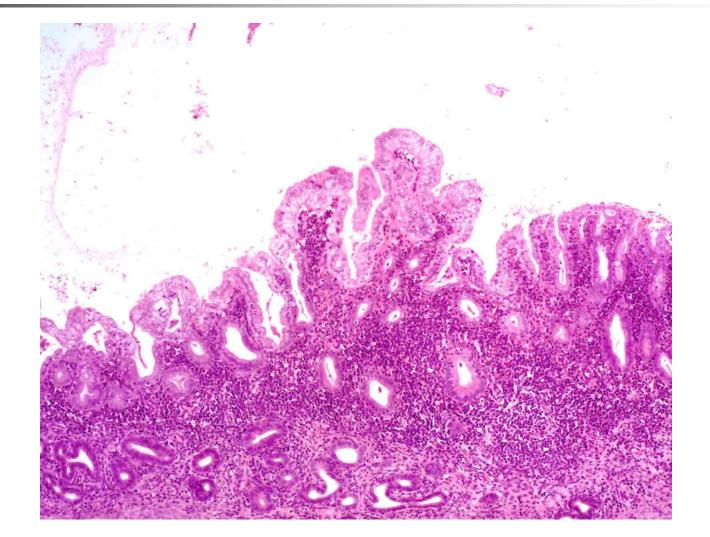





## Post breeding induced endometritis

- Focus on mare
- Occurs in many species pigs, dogs





## **Endometrial biopsy**

- Cows
- Horse
  - Well established protocols
  - Kenney and Doig
- Camelid
- Dog
  - Initial development by Dr Don Schlafer, Cornell University





# Equine endometrial biopsy

- Likelihood of live foaling
  - Grade I 80+
  - Grade IIA 50-80%
  - Grade IIB 10-50%
  - Grade III <10%</li>
- Pathologists grade often different to Theriogenologists
- Inconsistency in how different pathologists grade
- Description more important
  - Stage of cycle
  - Inflammation
  - Fibrosis
  - Compartments





# Evaluation of endometrial biopsy

- Use a 'synoptic report' approach
- Suitability of sample
- Stage of cycle
- Cells: neutrophils, lymphocytes, plasma cells, lymphoid follicles
- Fibrosis nests
- Compartments: luminal, epithelium, Stratum compactum, stratum lucidum, glands, deeper structures, blood vessels



D.H. Schlafer (2007) Equine endometrial biopsy: Enhancement of clinical value by more extensive

# Equid: Endometrial biopsy

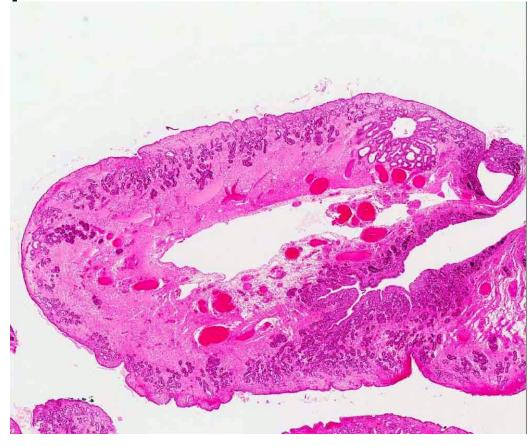

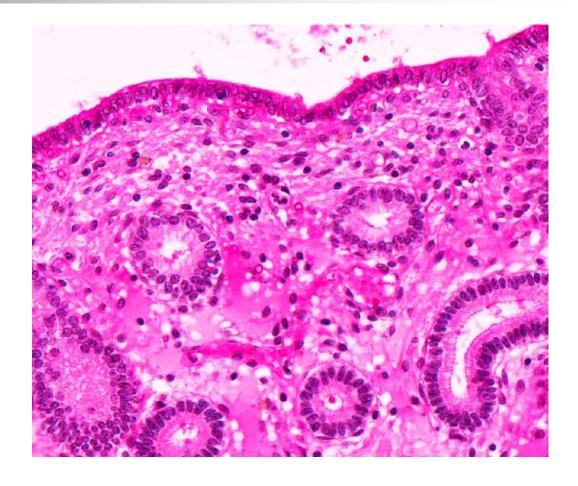







### Female Genital Pathology

Ovary
Uterine tube
Uterus

Cervix

Vagina Vulva Degeneration cell death
Disturbances of growth
Circulatory disturbances
Minerals and pigments
Inflammation





# Canid: Cervical hypertrophy

Typical history is a mass in the uterus

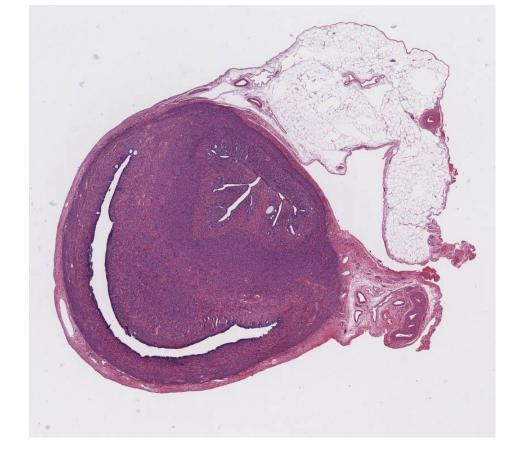

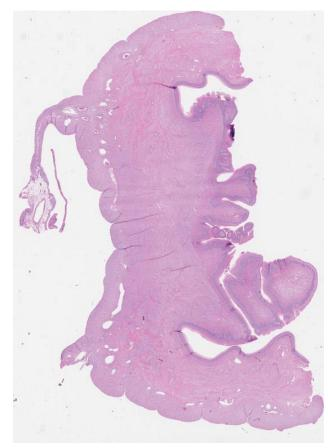





### Female Genital Pathology

Ovary
Uterine tube
Uterus
Cervix
Vagina

**Vulva** 

Degeneration cell death
Disturbances of growth
Circulatory disturbances
Minerals and pigments
Inflammation



# Canid: vaginal hypertrophy

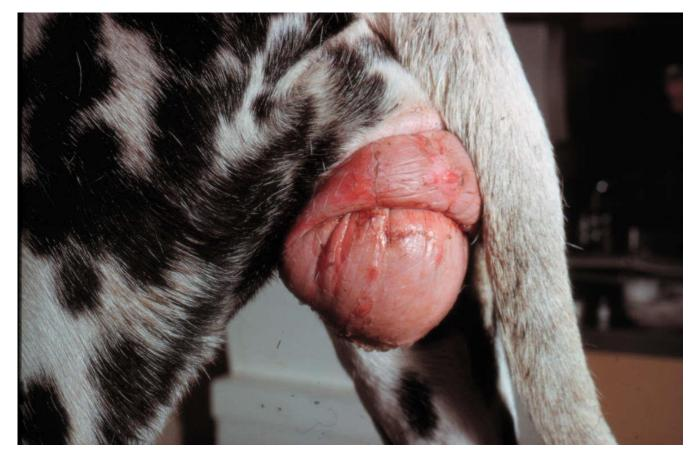



Photograph compliments of Dr Cathy Gartley

# Canid: Vaginal hypertrophy - prolapse

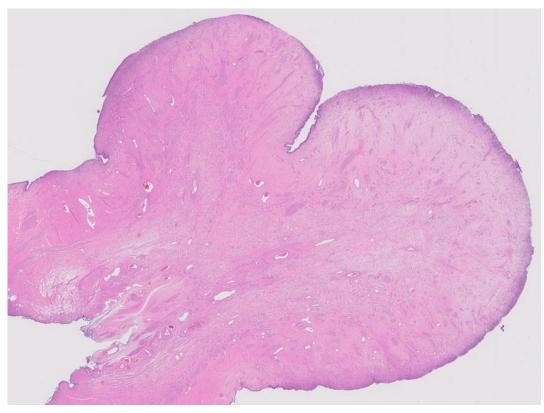

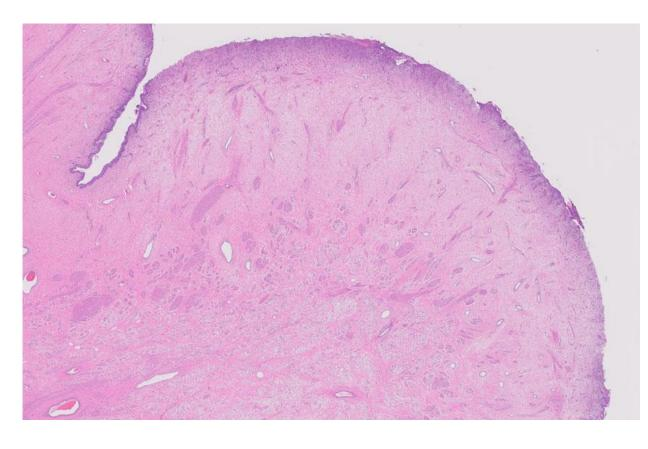



## Canid: Vaginal polyps

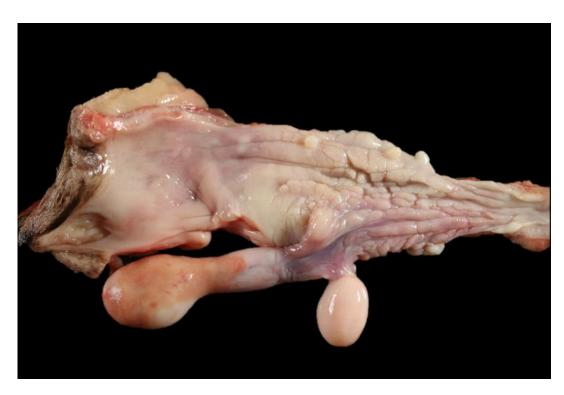

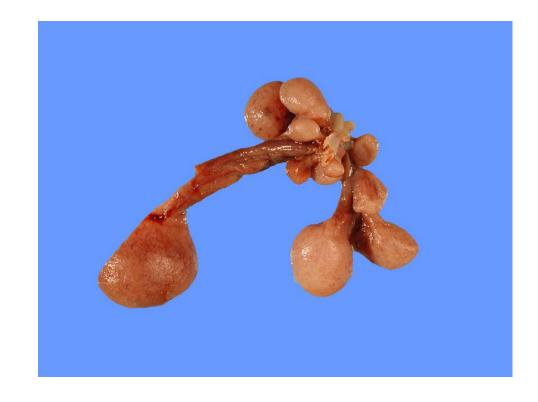



Photograph compliments of Dr Fernanda Castillo





## Canid: Vaginal polyp

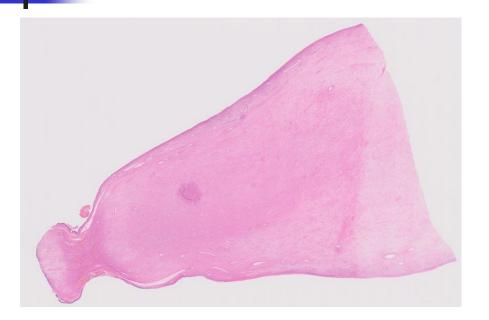

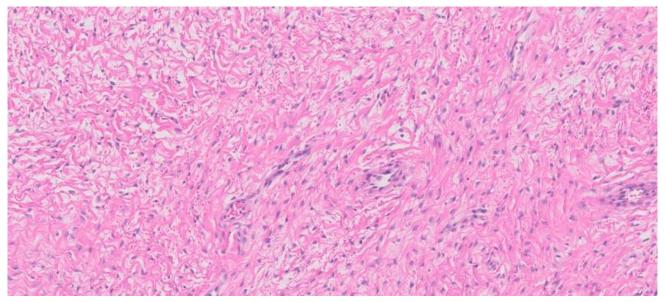

Pathogenesis: recurrent vaginal edema from successive estrus periods - ventral floor of vagina – polyps – with time become fibrotic.





- Epithelial
  - Urothelial carcinoma of vagina
  - Adenocarcinoma of vulva
  - Papilloma
  - Squamous cell carcinoma of vulva
- Mesenchymal
  - Smooth muscle tumour
- Round cell
  - Canine transmissible venereal tumor
- Other





- Pathogenesis
  - Actinic/solar transformation
  - Papillomaviral promotion
  - Unknown

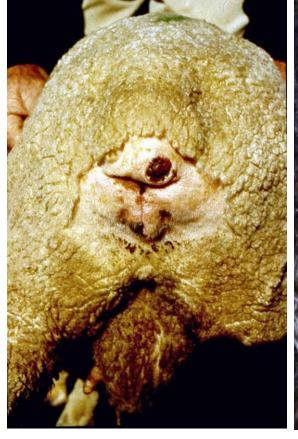

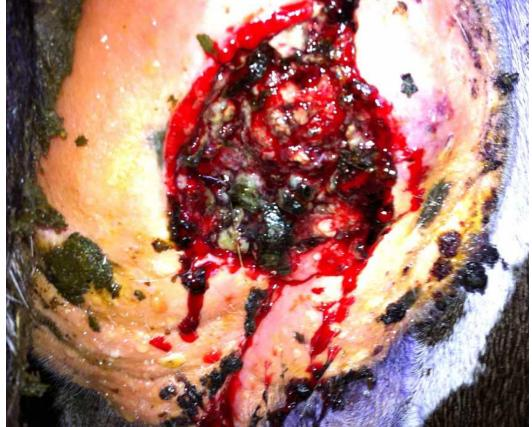



Photograph complements of Dr Philip Ladds

Photograph complements of Dr Alexix Berrocal



Equus caballus Papillomavirus II

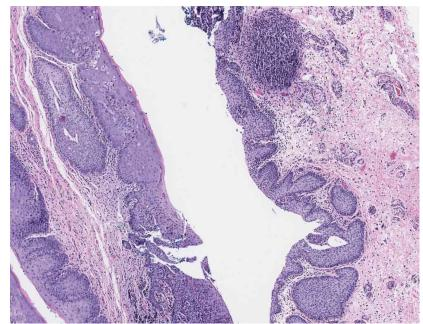



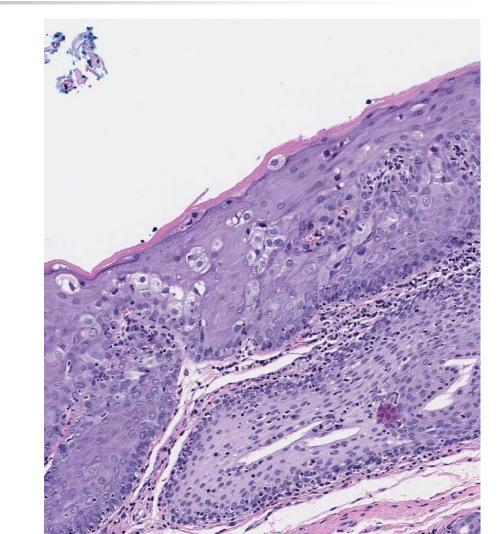



### Equid: Vulval squamous cell carcinoma

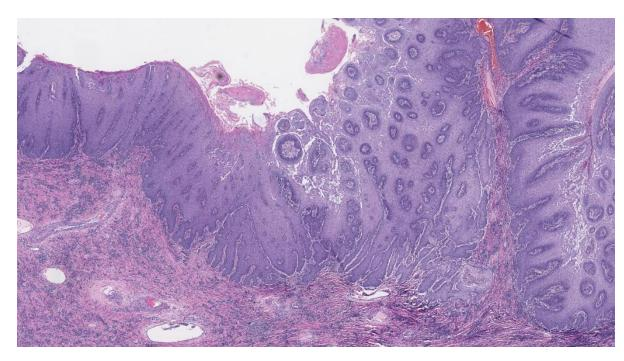

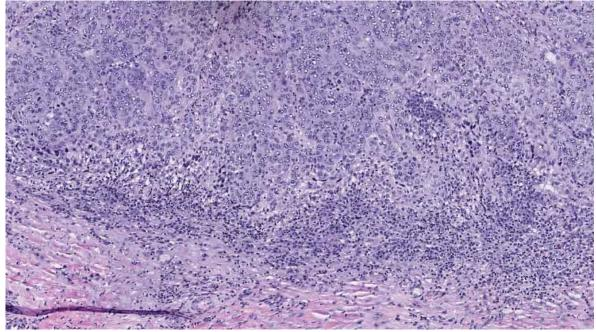





## Canid: Vaginal carcinoma

- At opening of urethra
- Looks like urothelial carcinoma

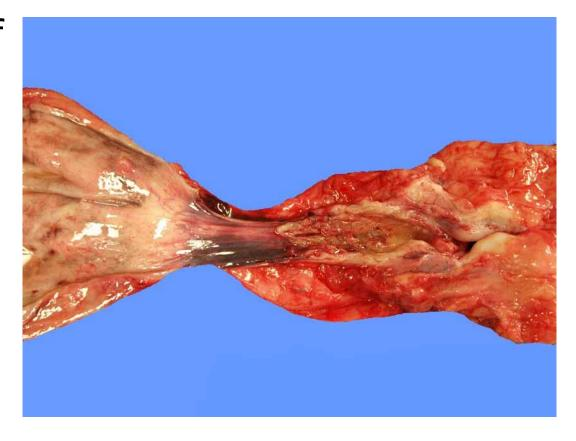



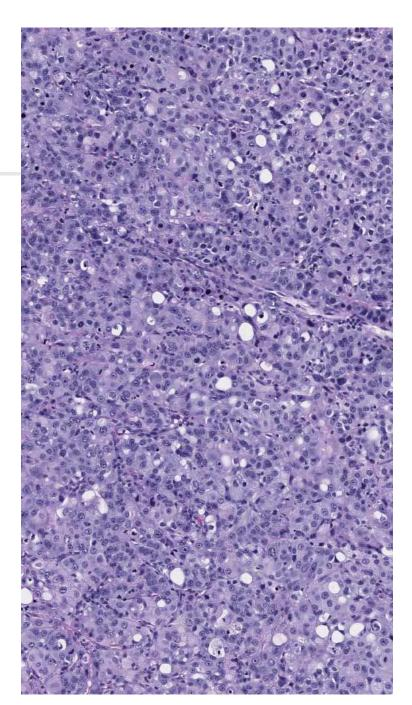

### Canid: Smooth muscle tumor - leiomyoma

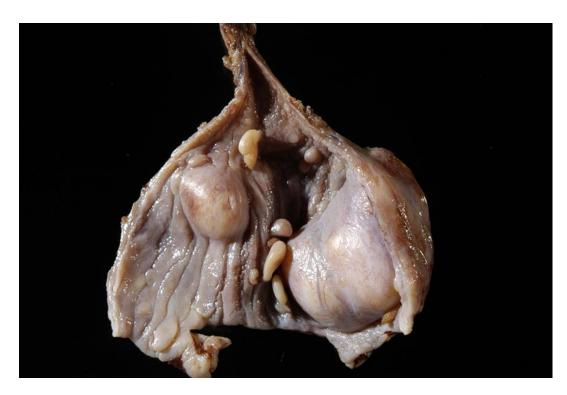

Photograph compliments of Dr Linden Craig



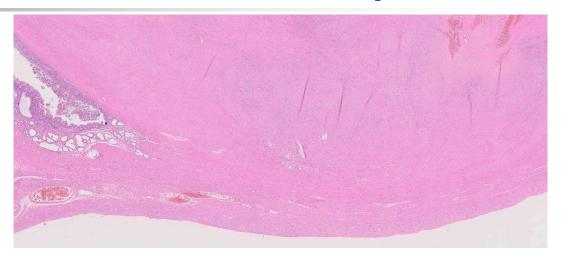

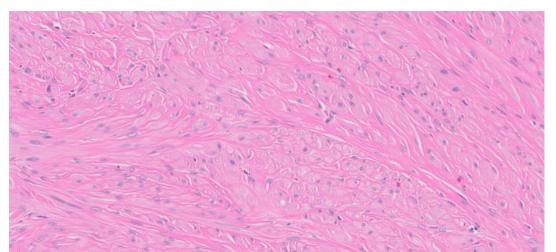

#### Canid: Canine Transmissible Venereal Tumor

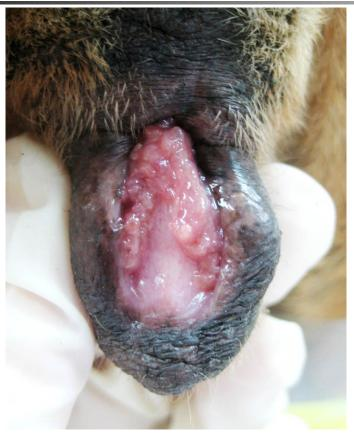



ONTARIO

VETERINARY COLLEGE
DEPARTMENT OF PATHOBIOLOGY

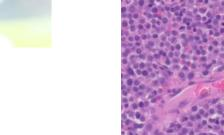

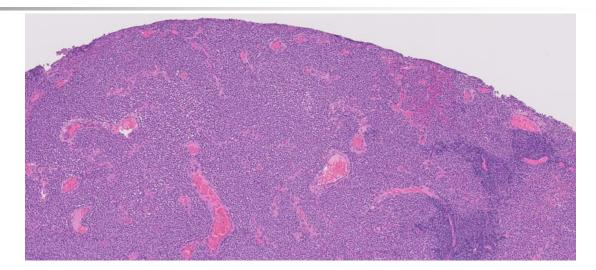

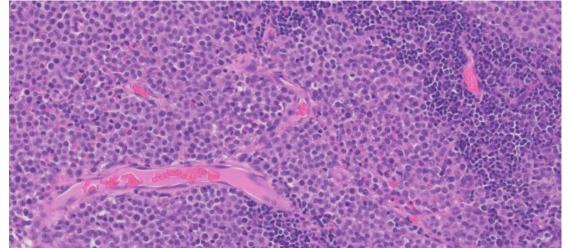





# Vaginitis/vulvitis

- Alphaherpesvirus
- Ureaplasma diversum
- Mycoplasma
- Granular vulvitis Lymphoid hyperplasia



## Herpesviral vulvitis

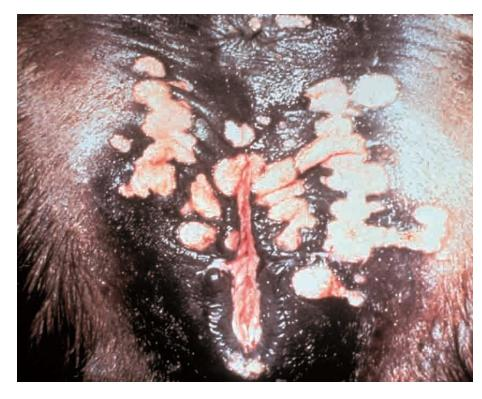

Equid alphaherpesvirus-3
Equine coital exanthema



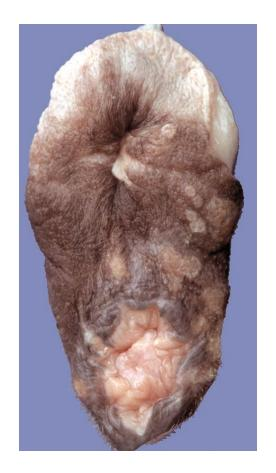

Caprine alphaherpesvirus-1



## Bovid: Vulvitis and vaginitis

- Ureaplasma diversum
  - 'granular' vulvitis
- Histophilus somni
- Bovine alphaherpesvirus 1

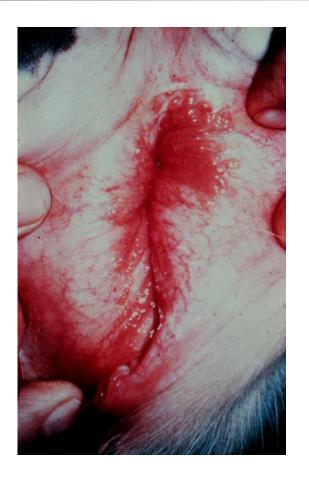

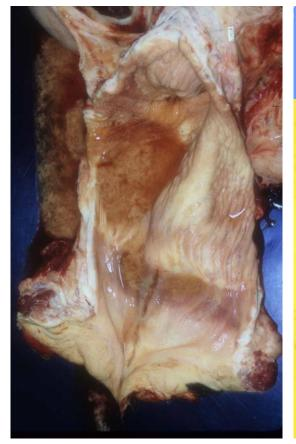

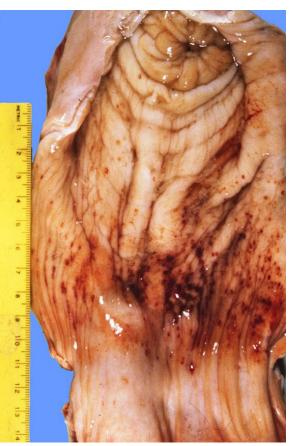



# Vulvitis – lymphoid nodular hyperplasia

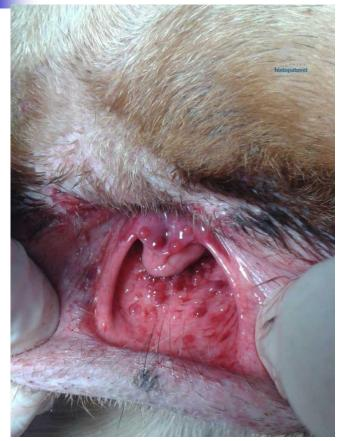

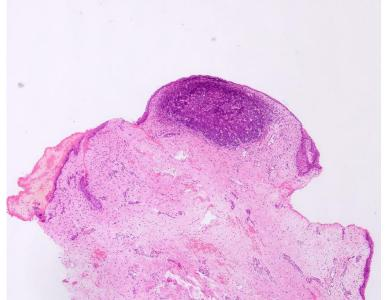

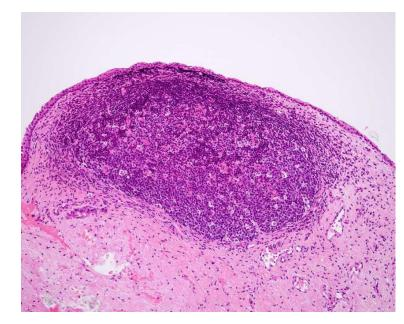



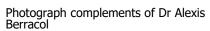

ONTARIO Berracol
VETERINARY COLLEGE
DEPARTMENT OF PATHOBIOLOGY

### Canid: Clitoral adenocarcinoma

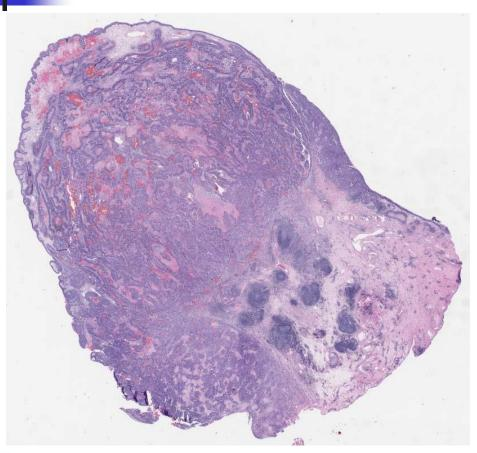

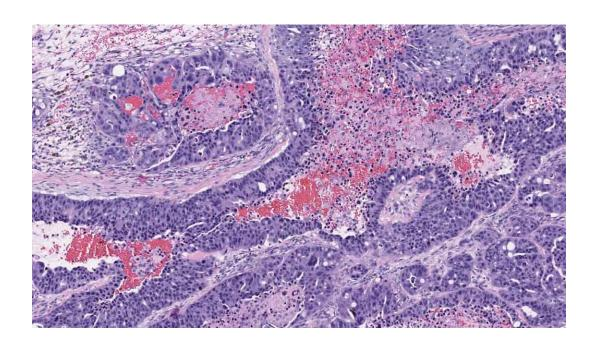





# Canid: Clitoral hypertrophy

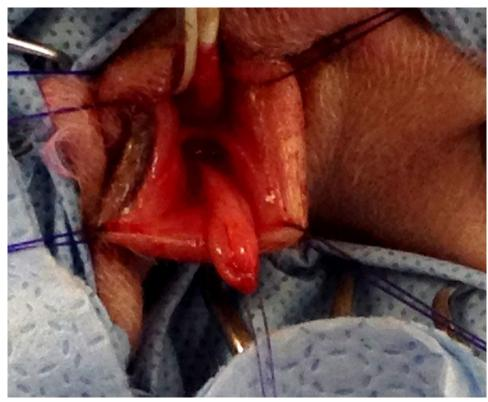



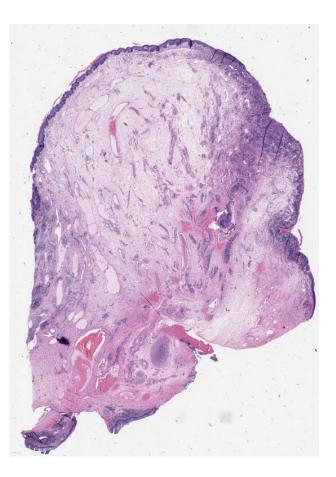

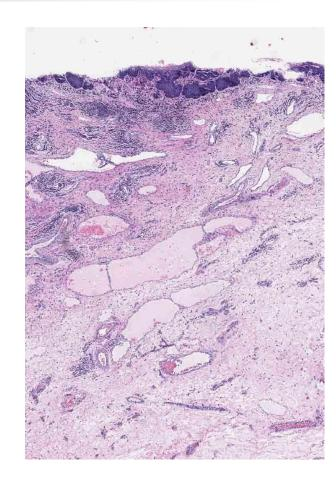





#### Where to next?

Failure of Pregnancy

